

# Imaging of the Long Head of Biceps Tendon and Rotator Interval

David McKean, MA (Oxon), BM, BCh, FRCR<sup>1,2</sup> James Teh, BSc, MBBS, MRCP, FRCR<sup>3</sup>

<sup>1</sup>Stoke Mandeville Hospital, Buckinghamshire Healthcare NHS Trust, Aylesbury, United Kingdom

<sup>2</sup>Cleveland Clinic London, London, United Kingdom

<sup>3</sup>The Nuffield Orthopaedic Centre, Oxford University Hospitals NHS Trust, Oxford, United Kingdom

Address for correspondence David McKean, MA (Oxon) BM, BCh, FRCR, Buckinghamshire Healthcare NHS Trust, Stoke Mandeville Hospital, HP21 8AL, United Kingdom (e-mail: David.Mckean@nhs.net).

Semin Musculoskelet Radiol 2022;26:566–576.

## Abstract

### Keywords

- ▶ rotator interval
- ▶ long head of biceps
- ▶ anatomy
- ▶ function
- ▶ shoulder

This article reviews the imaging and common pathology of the long head of biceps tendon and rotator interval (RI). This area of complex anatomy plays a crucial role in normal shoulder function. Injury or abnormality of the RI may contribute to a range of shoulder pathology, such as biceps instability, tendinopathy, and frozen shoulder. Understanding the normal and pathologic appearances of the RI structures is crucial for a correct diagnosis and directing treatment.

The rotator interval (RI), composed of many of the vital structures that play a critical role in the function of the shoulder, is implicated in a range of pathologic conditions. Its complex anatomy can make a correct diagnosis challenging. Knowledge of the normal appearance and common pathology of the RI is important for the treatment of many shoulder conditions.

## Anatomy

During its intra-articular course, the long head of the biceps (LHB) passes through the RI, a triangular defect in the rotator cuff formed by the protrusion of the coracoid process between the tendons of the supraspinatus and subscapularis. It is located in the anterosuperior part of the shoulder and was first defined by Neer et al.<sup>1</sup>

This space is bordered superolaterally by the anterior edge of the supraspinatus tendon and inferiorly by the upper edge of the subscapularis tendon. The base of the triangle corresponds to the base of the coracoid process and the apex of the transverse ligament. Within the RI, the long head of the biceps tendon (LHBT) is stabilized by a capsuloligamentous complex called the bicipital pulley, formed by the coracohumeral and superior glenohumeral ligaments.<sup>2</sup>

The coracohumeral ligament (CHL) originates outside the glenohumeral joint at the base of the coracoid process of the

scapula, broadens to merge with the RI capsule, and splits laterally into two bands that span the bicipital groove. The larger lateral band of the CHL inserts on the anterior edge of the supraspinatus tendon and greater tuberosity. The smaller medial band inserts on the subscapularis tendon (SSC), the transverse humeral ligament, and the lesser tuberosity (▶ **Figs. 1,2,3,4**). The fibers of the CHL interdigitate with those of the anterior supraspinatus and superior subscapularis tendon.

The superior glenohumeral ligament (SGHL) is a thickening of the glenohumeral joint capsule that typically originates from the superior glenoid labrum next to the supraglenoid tubercle. It crosses the floor of the RI deep to the CHL and LHBT, and inserts onto a small depression called the fovea capitis of the lesser tuberosity<sup>3</sup> (▶ **Fig. 1**). As the SGHL crosses the floor of the RI, it may fuse with the medial CHL. The LHBT is between the capsuloligamentous sling formed by the CHL and the SGHL. These structures help maintain the LHB tendon within the bicipital groove.<sup>4</sup>

A less widely studied part of the RI is the coracoglenoid ligament that arises from the supraglenoid tubercle. It covers the top of the glenoid rim and superior labrum to insert on the middle of the coracoid process, forming part of the anterosuperior capsuloligamentous complex of the shoulder.<sup>5</sup>

Distal to the biceps pulley, the LHBT exits the articular joint space and enters the bicipital groove between the greater and lesser tuberosities. The LHBT sheath is a synovial reflection



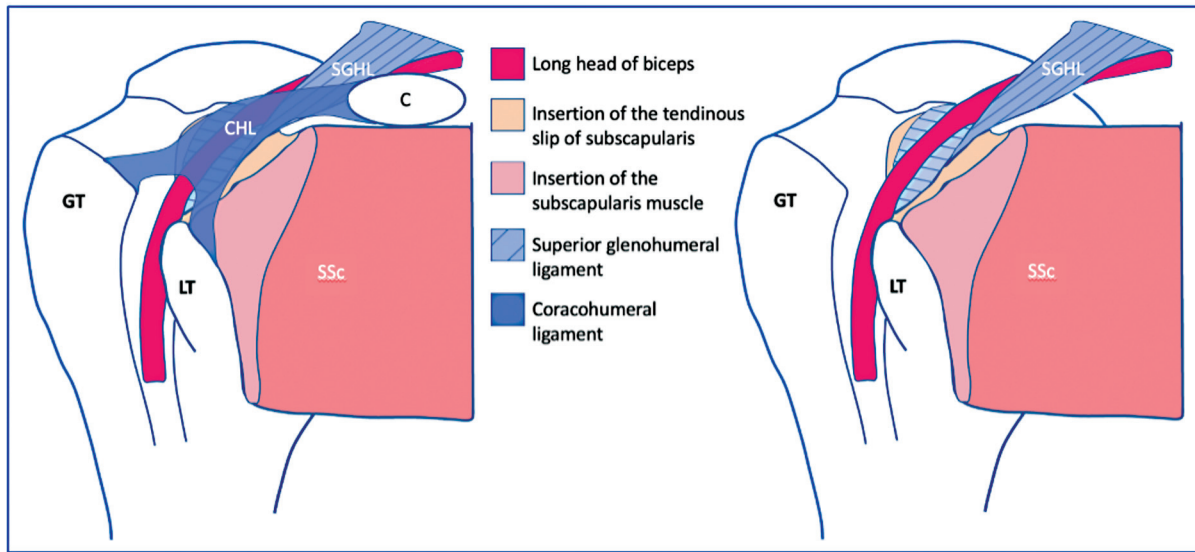

**Fig. 1** Illustration of the rotator interval showing the sling-like band formed by the coracohumeral ligament (CHL) and superior glenohumeral ligament (SGHL) surrounding and stabilizing the long head of biceps tendon (LT) proximal to the bicipital groove. C, coracoid process; SSC, superior margin of subscapularis.

that is in continuity with the glenohumeral joint capsule.<sup>6</sup> Within the proximal bicipital groove, the LHB is covered by the “transverse ligament” that represents the confluence of the subscapularis, supraspinatus, and coracohumeral ligaments.<sup>5,7</sup> However, the transverse ligament is thought to play a relatively minor role in stabilizing the LHBT.<sup>8</sup>

Within the LHBT sheath, a membrane extending from the humeral groove to the LHB, known as a vinculum, may be

seen (► **Fig. 5**). It is believed to contribute to the vascular supply of the tendon and may have a role in preventing tendon retraction and Popeye deformity following intra-articular LHBT rupture.

### Long Head Biceps Tendon Variants

A wide range of anatomical variants of the LHBT have been reported, such as aberrant intra- and extra-articular tendon origins and congenital absence. These variants are reported



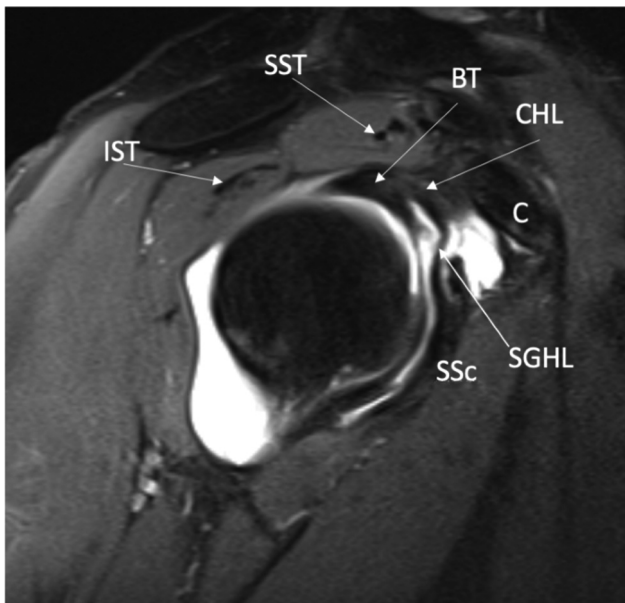

**Fig. 2** Magnetic resonance arthrogram showing the boundaries of the rotator interval (RI) with the coracoid process (C) at its base, bounded superiorly by the anterior margin of the supraspinatus tendon (SST) and inferiorly by the superior margin of subscapularis (SSC). The coracohumeral ligament (CHL) forms the roof of the RI with the superior glenohumeral ligament (SGHL) at the medial border of the RI. BT, long head of biceps tendon; IST, infraspinatus tendon.

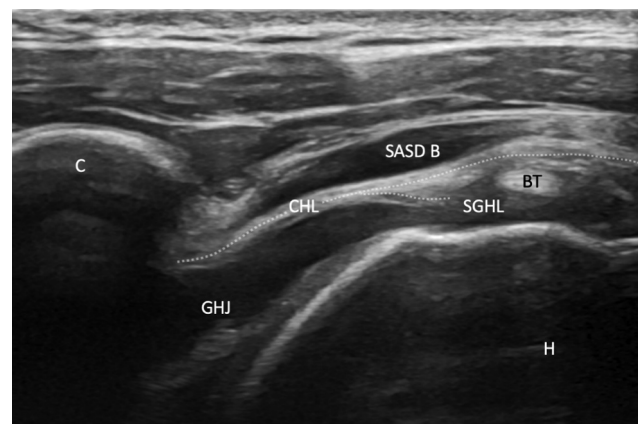

**Fig. 3** Ultrasongraphy following glenohumeral joint (GHJ) and subacromial subdeltoid bursa (SASD B) injections showing the structures of the rotator interval (RI). Fluid in the GHJ and SASD bursa outlines the extracapsular coracohumeral ligament (CHL) that arises from the base of the coracoid and extends laterally forming two bands. The larger lateral band forms the roof of the RI and inserts on the anterior edge of the supraspinatus tendon and greater tuberosity. The smaller medial band inserts on the subscapularis tendon (SSC), the transverse humeral ligament, and the lesser tuberosity. The superior glenohumeral ligament (SGHL) is seen at the medial border of the RI. These ligaments form a sling around the long head of biceps tendon (BT). C, coracoid process; H, humeral head.

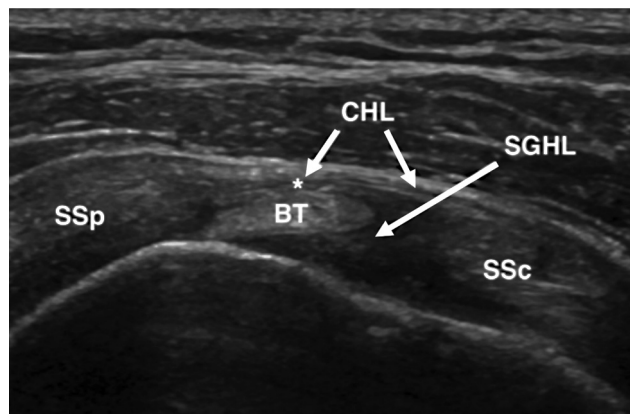

**Fig. 4** Ultrasonography of the rotator interval (RI). The roof of the RI is formed by the coracohumeral ligament (CHL); the floor is formed by the superior glenohumeral ligament (SGHL). It is bordered medially by the subscapularis tendon (SSc) and medially by the supraspinatus tendon (SSp). BT, long head of biceps tendon.

to occur with a frequency of 1.9 to 7.4%.<sup>9–11</sup> Dierickx et al developed a classification of 12 variant types.<sup>9</sup> The most common subgroup is mesotenons, where a synovial band connects the LHB to the adjacent rotator cuff or capsule that may act as a block to tendon sliding. Another well-recognized subtype is adherent variants, where the LHBT adheres to the adjacent rotator cuff tendons or capsule.<sup>11</sup> The relationship between these variants and the incidence of shoulder joint pathology remains controversial. However, absence of the LHBT was reported to be associated with other congenital abnormalities, such as spina bifida, congenital inguinal hernia, limb abnormalities, VATER syndrome, glenoid dysplasia, and multidirectional instability.<sup>12–14</sup> Accessory heads of the LHBT are present in 9.1 to 22.9% of people, depending on ethnic group (►Fig. 6). Supernumerary bicapital heads may



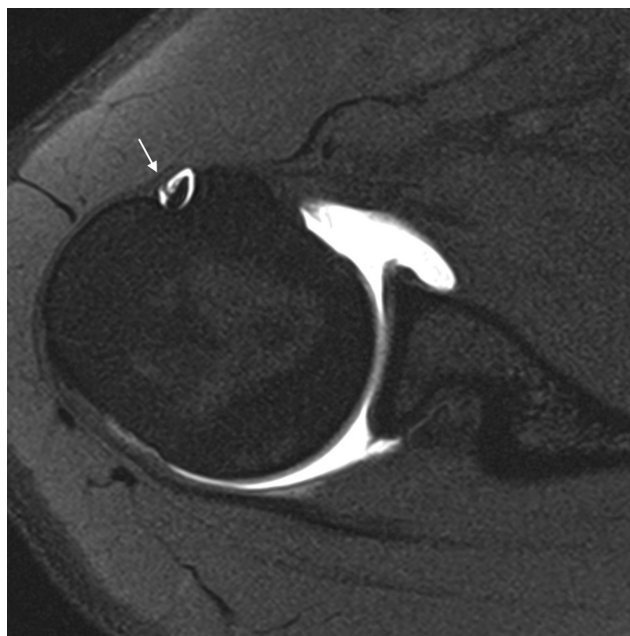

**Fig. 5** Magnetic resonance arthrogram showing a vinculum within the synovial sheath of the long head of biceps tendon (white arrow).



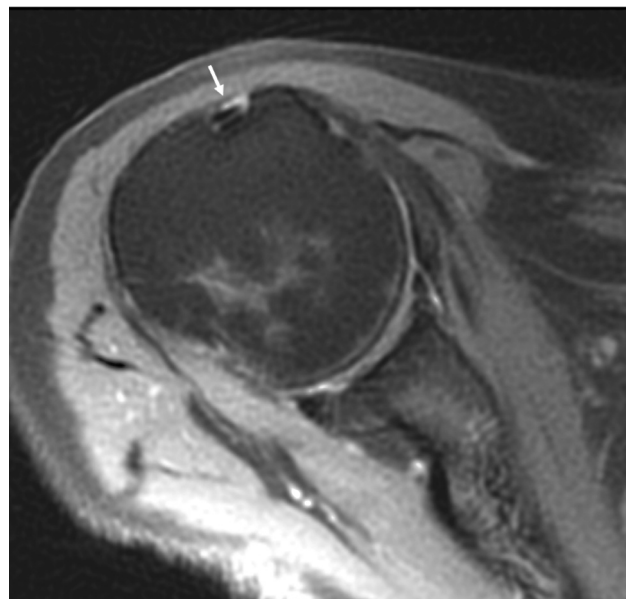

**Fig. 6** Magnetic resonance imaging showing two long head of biceps tendons (white arrow) within the bicipital groove.

arise from the superior joint capsule of the glenohumeral joint, from the greater or lesser tuberosities, or from the coracoid process.<sup>15</sup> In cases of a double tendon origin, some authors have suggested that the structure arising from the superior joint capsule represents an aponeurotic expansion rather than a true tendinous structure.<sup>16</sup>

### Instability of the Long Head of Biceps Tendon

Instability of the LHBT is a common cause of shoulder pain secondary to disruption of the RI structures.<sup>17</sup> The capsuloligamentous sling formed by the SGHL and CHL stabilizes and buttresses the LHB as it curves sharply from the intertubercular groove to the supraglenoid tuberosity (►Figs. 1 and 8).

In addition to the biceps pulley ligaments, the superior insertion of the subscapularis tendon is thought to play a crucial role in maintaining integrity of the biceps pulley.<sup>18,19</sup> The superior most fibers of the SGHL attach to the upper margin of the lesser tuberosity. A further tendinous slip extends superiorly and passes deep to the LHBT, inserting onto the fovea capitis of the humerus (►Figs. 7, 8, and ►Fig. S1). This helps prevent anteromedial displacement of the LHBT. Disruption of the rotator cuff tendons may often extend to involve the biceps pulley structures with associated LHBT instability.

The initial findings of biceps instability may be subtle with minor medial displacement of the LHBT. However, severe subluxation or dislocation of the LHBT from the bicipital groove may be readily shown on imaging. Several classification systems have been proposed. Bennett<sup>8</sup> described five patterns of biceps instability; Walch et al<sup>20</sup> and Habermeyer et al<sup>21</sup> proposed four types of bicapital dislocation. More recently, Martetschläger et al proposed a simplified



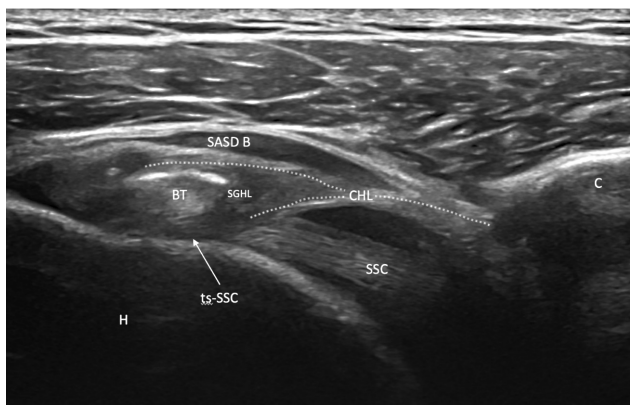

**Fig. 7** Ultrasonography following glenohumeral joint (GHJ) and subacromial subdeltoid bursa (SASD B) injections showing the structures of the rotator interval (RI). Fluid in the GHJ and SASD B outlines the extracapsular coracohumeral ligament (CHL) that arises from the base of the coracoid and extends laterally, forming two bands. The larger lateral band forms the roof of the RI and inserts on the anterior edge of the supraspinatus tendon and greater tuberosity. The smaller medial band inserts on the subscapularis tendon (SSC), the transverse humeral ligament, and the lesser tuberosity. The superior glenohumeral ligament (SGHL) is seen at the medial border of the RI with a tendinous slip that passes deep to the long head of biceps tendon (BT) to insert onto the fovea capitis of the humerus. These ligaments form a sling around the BT. ts-SSC, tendinous slip of subscapularis tendon. C, coracoid process.



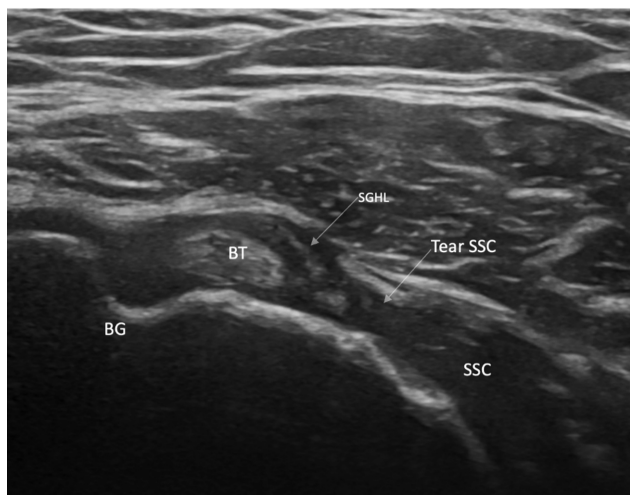

**Fig. 8** Ultrasonography of type 1 instability. There is medial displacement of the long head of biceps tendon (BT) within the bicipital groove (BG) secondary to a tear of the subscapularis tendon (SSC). Further medial subluxation is prevented by intact superior glenohumeral ligament (SGHL). SSC, subscapularis tendon.

classification of direct pulley lesions: type 1, lesion of the medial pulley (medial CHL and/or SGHL); type 2, lesion of the lateral pulley (lateral CHL); and type 3, lesion of the medial and lateral pulley slings.<sup>22</sup> Resnick proposed a variation of Habermeyer, proposing six patterns of instability. Using this classification system, in type 1 injuries there is minor medial displacement of the LHBT within the bicipital groove secondary to a tear of the subscapularis tendon; however, medial subluxation is prevented by intact bicipital pulley structures (►Fig. S2).

In type II injuries, there is injury to the medial SGHL part of the bicipital pulley with mild medial subluxation of the LHBT. However, the intact subscapularis tendon prevents further dislocation (►Fig. S3).

In type III injuries, there is injury of the SGHL and an intrasubstance tear of the subscapularis tendon that allows for extra-articular dislocation of the LHBT. However, intact deep fibers of the subscapularis tendon prevent intra-articular dislocation (►Fig. S4).

In type IV injuries, disruption of the CHL roof of the bicipital pulley allows for extra-articular tendon dislocation that may lie superficial to the subscapularis tendon. These injuries of the lateral parts of the bicipital pulley are often associated with partial- or full-thickness tears of the supraspinatus tendon (►Fig. S5).

In type V injuries, tears of the medial and lateral limbs of the coracohumeral and superior glenohumeral ligaments, combined with a full-thickness tear of the subscapularis tear of the SGHL, allows for intra-articular dislocation of the LHBT. Intact inferior fibers of the subscapularis tendon mean that the LHBT moves from a dislocated intra-articular position to an extra-articular position anterior to the subscapularis inferiorly (►Fig. S6).

In type VI injuries, there is a tear of the medial parts of the bicipital pulley and detachment of the subscapularis tendon that allows the medially dislocated LHBT into the glenohumeral joint space (►Fig. S7).

### Imaging of Long Head of Biceps Pulley Lesions

In isolated pulley lesions, although the LHB may be unstable in its intra-articular course, it may not show gross instability of the extra-articular tendon. One indirect sign of a pulley injury is the so-called chondral print where increased mobility of the LHB erodes the humeral chondral surface. Although initially an arthroscopic finding,<sup>23</sup> Zappia et al reported this sign could be detected on ultrasonography (US) with high rates of sensitivity, specificity, and diagnostic accuracy for chondral print confirmed on arthroscopy<sup>24</sup> (►Fig. 9).



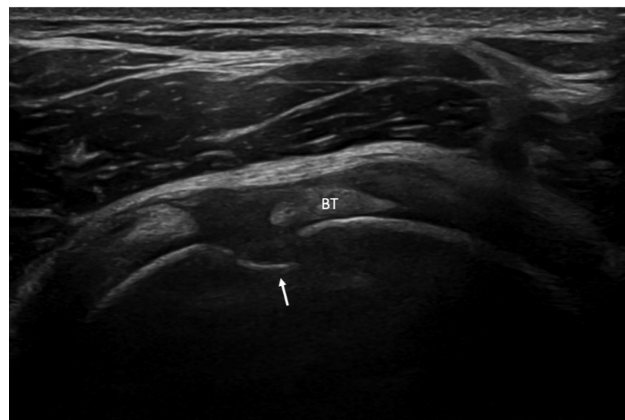

**Fig. 9** Chondral print (white arrow) next to the long head of biceps tendon (BT) at the level of the biceps pulley.



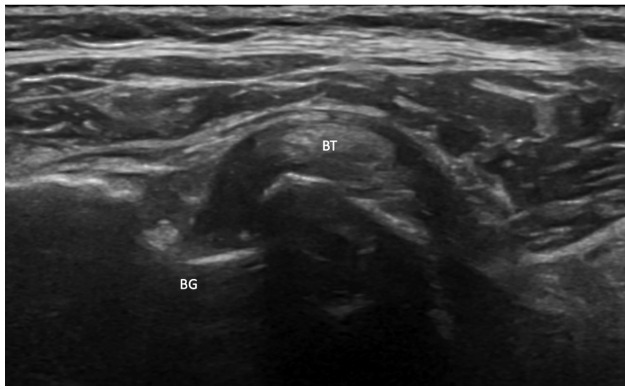

**Fig. 10** Ultrasonography showing medial subluxation of the long head of biceps tendon (BT) at the level of the bicipital groove (BG).



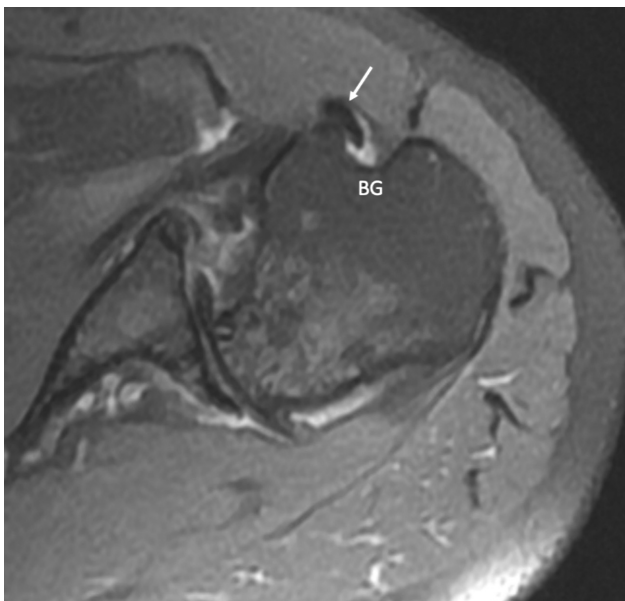

**Fig. 11** Corresponding magnetic resonance imaging showing medial subluxation of the long head of biceps tendon at the level of the bicipital groove (BG).

The ligaments of the bicipital pulley are often difficult to show on standard magnetic resonance imaging (MRI) sequences, and MR arthrography may allow for more accurate evaluation of the LHB and bicipital pulley injuries (►Fig. 2). Schaeffeler et al showed high accuracy in the detection of isolated pulley lesions using anterior and inferior displacement of the LHBT on sagittal oblique MR arthrogram images called the “displacement sign” on the oblique sagittal sequences.<sup>25</sup>

Both US<sup>4,26</sup> (►Fig. 10) and MRI<sup>27,28</sup> (►Fig. 11) have excellent diagnostic accuracy in identifying dislocation and subluxation of the LHBT. Frank subluxation of the LHB can be identified with medial displacement of the LHBT over the lesser tuberosity. It can then be seen anterior to the subscapularis tendon (►Fig. 12), within a tear of the subscapularis tendon (►Figs. 13 and 14), or deep to the subscapularis



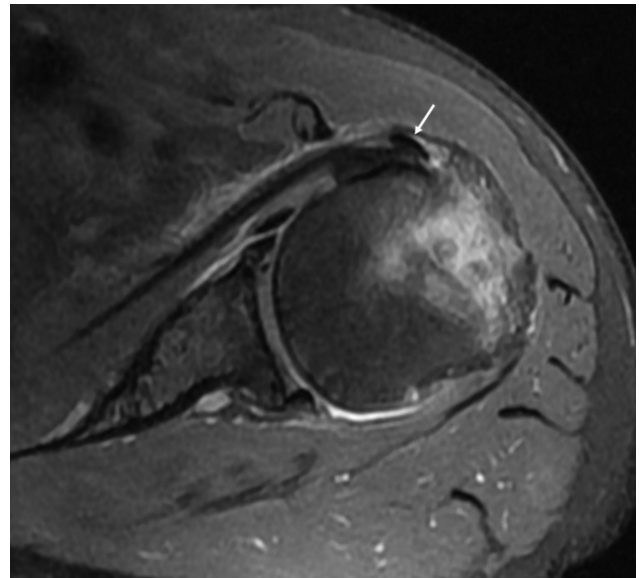

**Fig. 12** Magnetic resonance imaging showing type IV instability with the long head of biceps lying superficial to the subscapularis tendon.



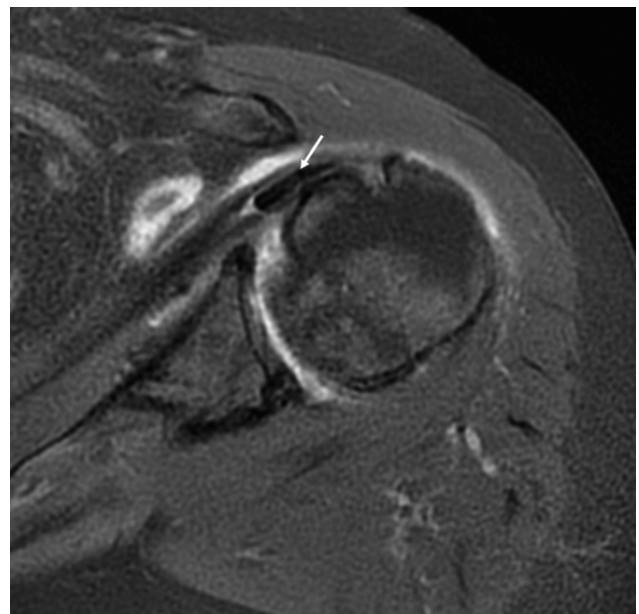

**Fig. 13** Magnetic resonance imaging showing type III instability with the long head of biceps tendon (LHBT) lying within an interstitial tear of the subscapularis tendon. Intact deep fibers of the subscapularis tendon prevent the intra-articular dislocation of the LHBT.

tendon within the glenohumeral joint (►Fig. 15). Rarely, the LHB tendon may be seen to dislocate posteriorly, which may be associated with a history of anterior glenohumeral dislocation (►Fig. 16).

MR arthrograms may also be useful in showing tears of the superior subscapularis tendon that may extend to involve the medial limb of the biceps pulley or the anterior leading edge of the supraspinatus tendon that may involve the lateral parts of the biceps pulley.



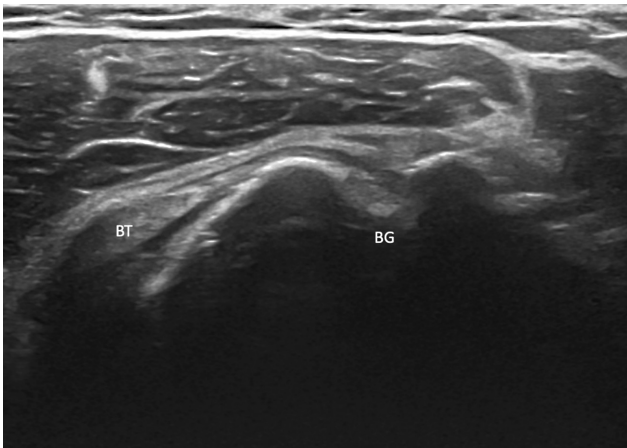

**Fig. 14** Ultrasonography showing type III instability with the long head of biceps tendon (LHBT) lying within an interstitial tear of the subscapularis tendon. Intact deep fibers of the subscapularis prevent intra-articular dislocation of the LHBT.

### Tendon Degeneration

Degeneration of the LHBT may occur secondary to a wide variety of pathologies, such as subacromial impingement, tendon instability, or tendon entrapment. Tendon degeneration may occur at any level of the tendon and is most

commonly secondary to repetitive mechanical stresses. In addition, a consistent zone of hypovascularity is reported to be found in the region of the LHBT most often prone to rupture. This area extends from midway through the glenohumeral joint to the proximal intertubercular groove. It may contribute to the risk of tendon degeneration that results in a range of histopathologic changes characterized by mucoid fibrous changes, increased vascularization, infiltration and replacement by adipocytes, and frequent chondrocytic/chondrometaplasia differentiations.<sup>29</sup> These tendinopathic changes are often associated with insidious, progressive chronic pain. Continued repetitive stresses may result in progressive tendon fibrillation, macroscopic partial tears, and eventually complete rupture.

Tendon thickening, flattening, or deficiency of the tendon may all be associated with tendon degeneration. In tendinopathy, the LHB may appear hypoechogenic on US, and color Doppler imaging may be useful to identify local tenosynovitis. LHBT MRI signal intensity may be difficult to assess due to the magic angle artifact and the abruptly curved course of the tendon. Magic angle artifact typically involves a short segment of the LHBT where the intratendinous collagen fibers are closest to the magic angle of 55 degrees relative to the main magnetic field, with focal increased signal on short TE images but normal signal on the corresponding T2-weighted images<sup>30</sup> (→Figs. 17 and 18).

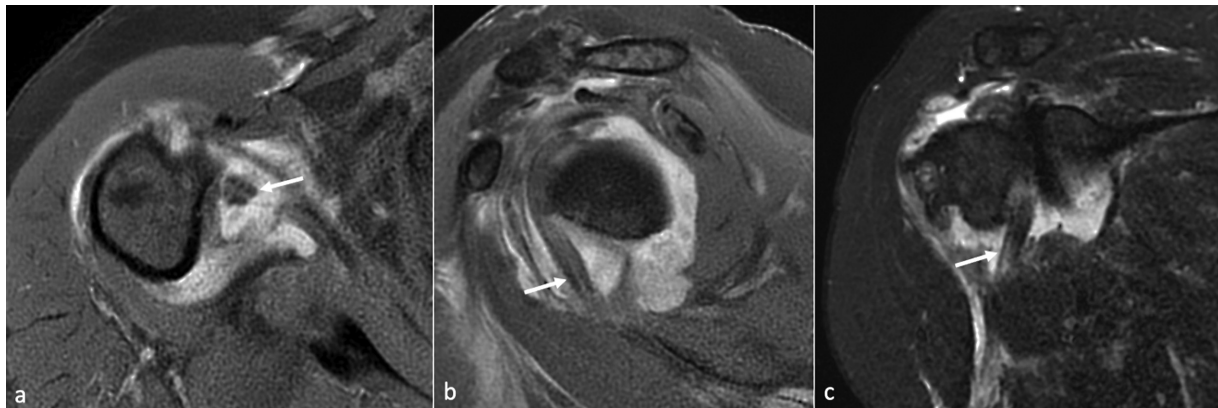

**Fig. 15** (a) Axial, (b) sagittal, and (c) coronal magnetic resonance imaging showing intra-articular dislocation with the long head of biceps tendon within the anterior glenohumeral joint (arrows).

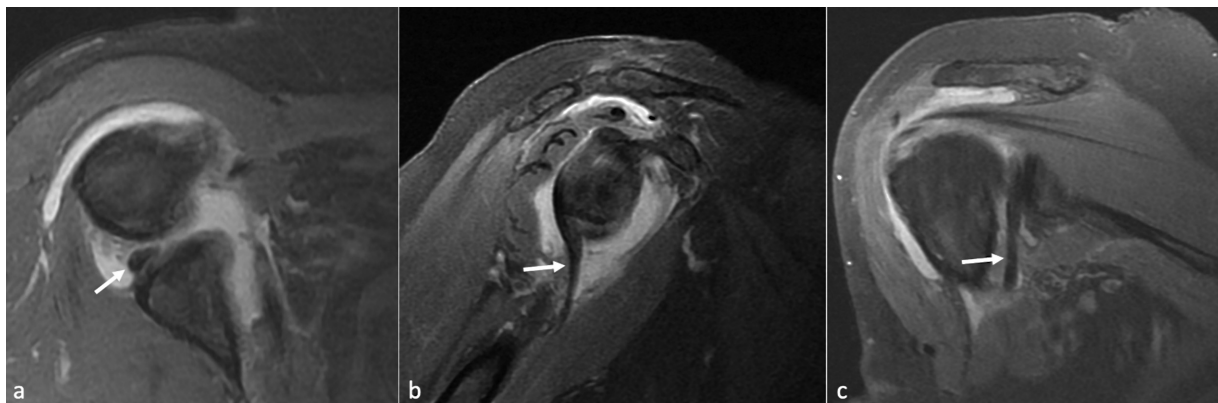

**Fig. 16** (a) Axial, (b) sagittal, and (c) coronal magnetic resonance imaging showing intra-articular dislocation with the long head of biceps tendon within the posterior glenohumeral joint (arrows).

This document was downloaded for personal use only. Unauthorized distribution is strictly prohibited.



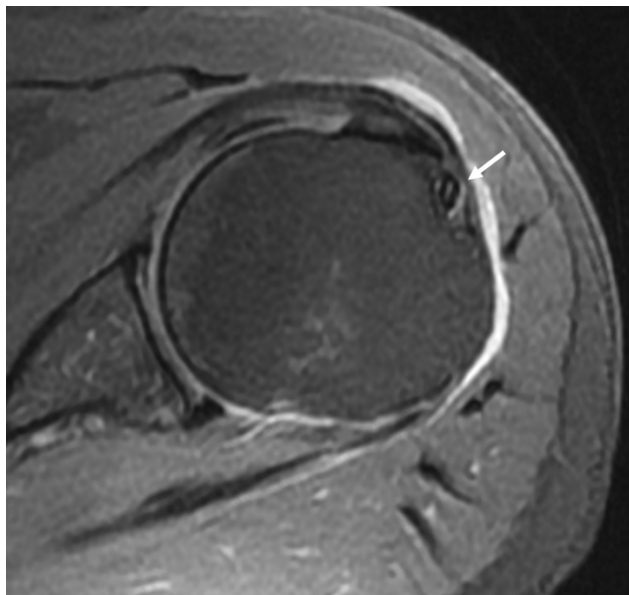

**Fig. 17** Axial magnetic resonance imaging showing intrasubstance hyperintense proton-density fat-saturated signal consistent with moderate tendinosis of the long head of biceps tendon (white arrow).



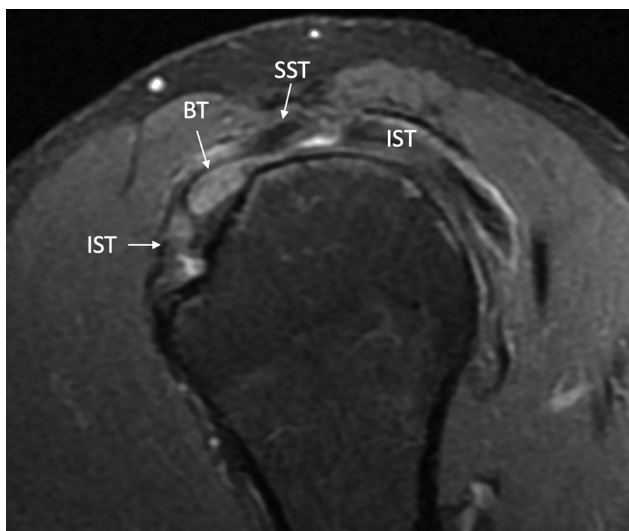

**Fig. 18** Sagittal magnetic resonance imaging showing intrasubstance hyperintense proton-density fat-saturated signal within the expanded intra-articular long head of biceps tendon (BT), consistent with severe tendinosis. IST, infraspinatus tendon; SST, supraspinatus tendon.

### LHB Tears and Tenotomy

Rupture of the LHB tendon is rare in a healthy tendon and usually associated with chronic tendon degeneration. Partial- and full-thickness tears typically occur within an area of relative hypovascularity, extending from midway through the glenohumeral joint to the proximal intertubercular groove.<sup>31</sup> A challenging subgroup of these injuries are partial-thickness tears of the LHBT proximal to the bicipital groove, known as “groove entry lesions.”<sup>32</sup> Magic angle arti-

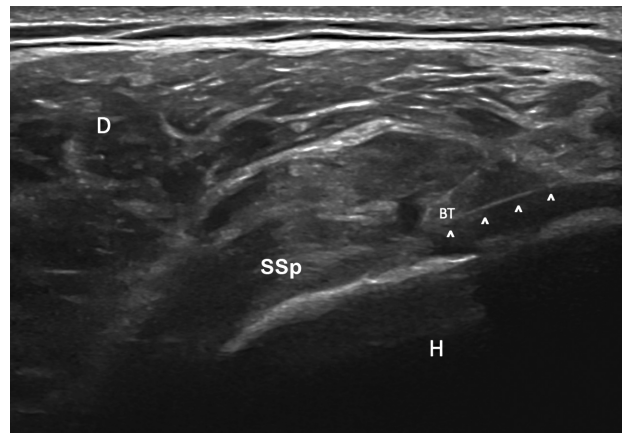

**Fig. 19** Ultrasonography images of long head of biceps tendon (BT) tenotomy. The triangular outline of the scalpel blade (^) can be seen passing through the BT at the level of the rotator interval. The subscapularis (SSp) tendon is intact; however, there is a full-thickness tear of the supraspinatus tendon. D, deltoid muscle; H, humeral head.

fact may obscure these injuries, and they are best detected on US or on long TE sequences.

Complete rupture of the LHBT may result in a “Popeye” deformity where retraction of the LHBT and muscle results in a prominent bulge over the anterior lateral part of the proximal arm. Complete rupture of the LHB often results in resolution of pain from underlying tendinosis, partial tear, or instability. Arthroscopic tenotomy is widely practiced, and more recent articles have described a technique for percutaneous US-guided tenotomy of LHBT<sup>33,34</sup> (→**Fig. 19**).

Partial-thickness tears of the LHBT may be detected as a focal change in tendon caliber. Intrasubstance delamination tears appear as longitudinally oriented intratendinous splits on US or longitudinally oriented intratendinous hyperintense fluid signal on MRI (→**Fig. 20**).



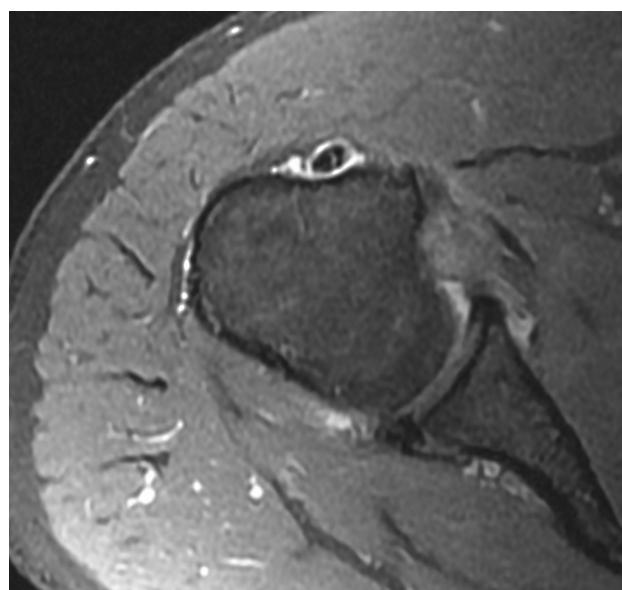

**Fig. 20** Axial magnetic resonance imaging showing linear hyperintense signal consistent with an intratendinous split of the long head of biceps tendon.



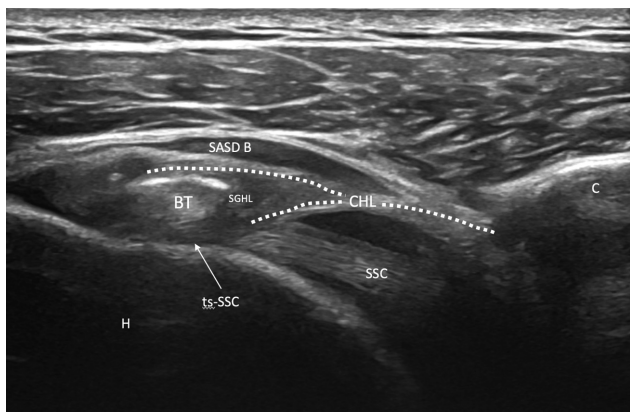

**Fig. 21** Ultrasonography shows measurement of coracohumeral ligament (CHL) thickness in a patient with severe frozen shoulder and grossly thickened hypoechoic CHL. C, coracoid process; H, humeral head.

## Frozen Shoulder

Frozen shoulder is a common condition characterized by globally restricted shoulder movement where radiographic findings other than osteopenia are absent. The underlying pathology is not well understood; however, it is believed to result in adhesion, thickening, and contraction of the glenohumeral capsule and glenohumeral ligaments that results in reduced capsular compliance.<sup>35,36</sup> The key structure usually affected first is the CHL that forms the roof of the rotator cuff interval. Tension of the CHL has an important role in the stability and range of motion (ROM) of the glenohumeral joint, particularly in external rotation.<sup>3,37</sup> The CHL normally consists of loose connective tissue and therefore is relatively flexible. However, this may be altered in frozen shoulder when there is contracture of the CHL, consisting of a dense matrix of type III collagen populated with fibroblasts and myofibroblasts.<sup>38</sup> Contraction of the CHL limits external rotation of the arm and is then followed by thickening and contraction of the glenohumeral joint capsule, which may further limit the ROM.<sup>39–42</sup> Surgical studies reported that coracohumeral release is associated with significant recovery of shoulder range of movement.<sup>43,44</sup>

Although frozen shoulder is primarily a clinical diagnosis, several typical imaging findings have been reported, such as thickening of the CHL (► **Fig. 21**), replacement of the normal RI fat, and thickening of the axillary recess or soft tissue edema within the RI and axillary recess soft tissues (► **Fig. 22**). However, the end points used in earlier imaging studies have been highly variable, preventing further meta-analysis.<sup>17</sup> Recent studies also showed that the stiffness of the CHL can be assessed using shear wave elastography and is increased in cases of frozen shoulder,<sup>45–47</sup> although further research is indicated to investigate the clinical utility of this finding (► **Fig. 23**).

Although conservative treatment is often pursued, frozen shoulder may result in permanent disability in a small number of individuals.<sup>48</sup> Physiotherapy, steroid injections, manipulation under general anesthesia, and arthroscopic



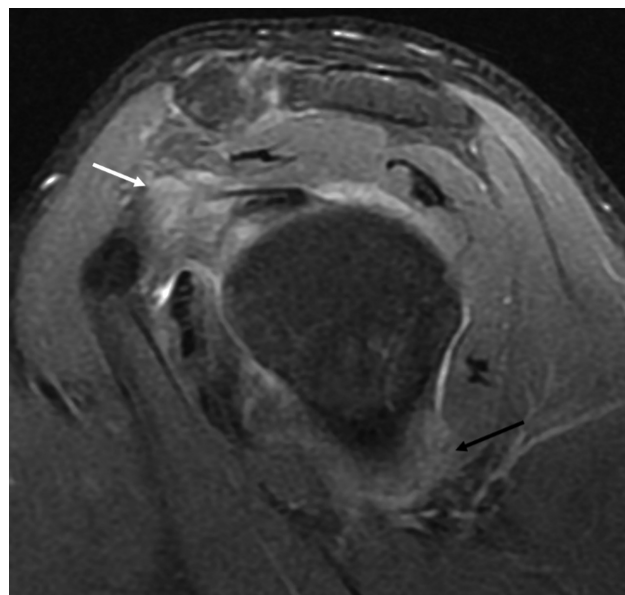

**Fig. 22** Sagittal oblique proton-density fat-saturated images of the shoulder showing diffuse hyperintensity of the rotator interval (white arrow) involving the coracohumeral ligament and superior glenohumeral ligament. In addition, there is diffuse hyperintensity of the inferior joint capsule (black arrow). The appearances were associated with significant loss of shoulder movement consistent with severe frozen shoulder.

capsular release are commonly used treatments.<sup>49</sup> Targeted injection of the RI (► **Fig. 24**) has been proposed as a potential treatment for frozen shoulder with promising results.<sup>50–54</sup> More recently, the combination of RI injection and immediate manipulation of the glenohumeral joint under local anesthetic block was reported to result in significant improvement in ROM and patient pain.<sup>55–57</sup>

## Rotator Interval Laxity

The glenohumeral joint has the greatest ROM of all human joints. Stability depends on a balance of static and dynamic stabilizers. Muscle contraction compresses the humeral head against the glenoid during physiologic ROM. The normal capsuloligamentous structures of the shoulder are redundant and lax throughout the midrange of shoulder motion and are only under tension when the joint approaches the limits of its ROM. The inferior glenohumeral ligament is believed to be the most important static stabilizer of the shoulder. This contrasts with the middle and superior glenohumeral ligaments that are often underdeveloped or congenitally absent and believed to play a relatively minor role in maintaining joint stability.<sup>58</sup> Some authors have suggested that RI capsule injuries may result in posterior and inferior glenohumeral joint instability and that patients with congenital deficiency of the RI may be at increased risk of inferior instability.<sup>17,59</sup> Injury or deficiency of the RI structures may be well shown on MR arthrogram. Extension of intra-articular contrast into the subcoracoid space has been associated with arthroscopically confirmed RI injuries in patients with shoulder instability.<sup>60</sup>





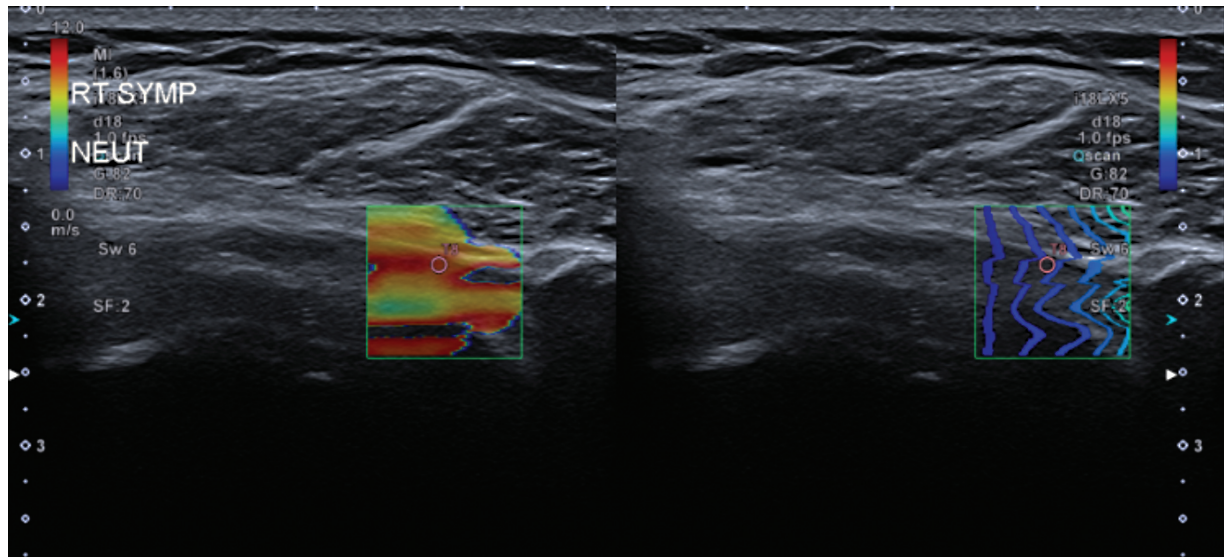

**Fig. 23** Measurement of the elastic modulus of the coracohumeral ligament using shear wave elastography.



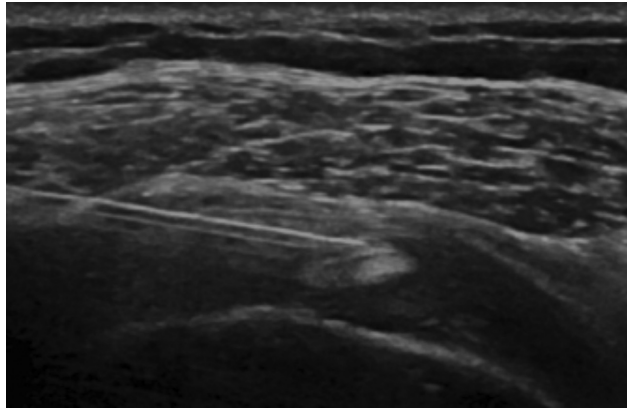

**Fig. 24** Transverse ultrasonography image of the rotator interval (RI) with the biceps tendon at the center of the image. Using a long-axis needle approach, the needle tip lies between the coracohumeral ligament, as it forms the roof of the RI, and the long head of biceps tendon below.

## Conclusion

The RI is an important anatomical region that plays a critical role in normal shoulder function. Although this area of complex anatomy can be difficult to image, further understanding of the typical and pathologic radiologic appearances of the RI structures and LHBT may allow for more accurate diagnoses and improved treatment options.

### Conflict of Interest

None declared.

## References

- 1 Neer CS II, Satterlee CC, Dalsey RM, Flatow EL. The anatomy and potential effects of contracture of the coracohumeral ligament. *Clin Orthop Relat Res* 1992;(280):182–185
- 2 Nakata W, Katou S, Fujita A, Nakata M, Lefor AT, Sugimoto H. Biceps pulley: normal anatomy and associated lesions at MR arthrography. *Radiographics* 2011;31(03):791–810
- 3 Harryman DT II, Sidles JA, Harris SL, Matsen FA III. The role of the rotator interval capsule in passive motion and stability of the shoulder. *J Bone Joint Surg Am* 1992;74(01):53–66
- 4 Tamborrini G, Möller I, Bong D, et al. The rotator interval—a link between anatomy and ultrasound. *Ultrasound Int Open* 2017;3(03):E107–E116
- 5 Zappia M, Castagna A, Barile A, Chianca V, Brunese L, Pouliart N. Imaging of the coracoglenoid ligament: a third ligament in the rotator interval of the shoulder. *Skeletal Radiol* 2017;46(08):1101–1111
- 6 Zappia M, Chianca V, Di Pietto F, et al. Imaging of long head biceps tendon. A multimodality pictorial essay. *Acta Biomed* 2019;90(5-S):84–94
- 7 MacDonald K, Bridger J, Cash C, Parkin I. Transverse humeral ligament: does it exist? *Clin Anat* 2007;20(06):663–667
- 8 Bennett WF. Subscapularis, medial, and lateral head coracohumeral ligament insertion anatomy. Arthroscopic appearance and incidence of “hidden” rotator interval lesions. *Arthroscopy* 2001;17(02):173–180
- 9 Dierickx C, Ceccarelli E, Conti M, Vanlommel J, Castagna A. Variations of the intra-articular portion of the long head of the biceps tendon: a classification of embryologically explained variations. *J Shoulder Elbow Surg* 2009;18(04):556–565
- 10 Kanatli U, Ozturk BY, Esen E, Bolukbasi S. Intra-articular variations of the long head of the biceps tendon. *Knee Surg Sports Traumatol Arthrosc* 2011;19(09):1576–1581
- 11 Jeong JY, Park SM, Park YE, Yoo JC. Morphological classification of anatomical variants of the intra-articular portion of the long head of the biceps brachii tendon and analysis of the incidence and the relationship with shoulder disease for each subtype. *J Orthop Surg (Hong Kong)* 2017;25(03):2309499017742207
- 12 Smith EL, Matzkin EG, Kim DH, Harpriste JK, Kan DM. Congenital absence of the long head of the biceps brachii tendon as a VATER association. *Am J Orthop* 2002;31(08):452–454
- 13 Franco JC, Knapp TP, Mandelbaum BR. Congenital absence of the long head of the biceps tendon. A case report. *J Bone Joint Surg Am* 2005;87(07):1584–1586
- 14 Mariani PP, Bellelli A, Botticella C. Arthroscopic absence of the long head of the biceps tendon. *Arthroscopy* 1997;13(04):499–501

- 15 Nakatani T, Tanaka S, Mizukami S. Bilateral four-headed biceps brachii muscles: the median nerve and brachial artery passing through a tunnel formed by a muscle slip from the accessory head. *Clin Anat* 1998;11(03):209–212
- 16 Moser TP, Cardinal É, Bureau NJ, Guillin R, Lanneville P, Grabs D. The aponeurotic expansion of the supraspinatus tendon: anatomy and prevalence in a series of 150 shoulder MRIs. *Skeletal Radiol* 2015;44(02):223–231
- 17 Petchprapa CN, Beltran LS, Jazrawi LM, Kwon YW, Babb JS, Recht MP. The rotator interval: a review of anatomy, function, and normal and abnormal MRI appearance. *AJR Am J Roentgenol* 2010;195(03):567–576
- 18 Arai R, Sugaya H, Mochizuki T, Nimura A, Moriishi J, Akita K. Subscapularis tendon tear: an anatomic and clinical investigation. *Arthroscopy* 2008;24(09):997–1004
- 19 Arai R, Mochizuki T, Yamaguchi K, et al. Functional anatomy of the superior glenohumeral and coracohumeral ligaments and the subscapularis tendon in view of stabilization of the long head of the biceps tendon. *J Shoulder Elbow Surg* 2010;19(01):58–64
- 20 Walch G, Nové-Josserand L, Boileau P, Levigne C. Subluxations and dislocations of the tendon of the long head of the biceps. *J Shoulder Elbow Surg* 1998;7(02):100–108
- 21 Habermeyer P, Magosch P, Pritsch M, Scheibel MT, Lichtenberg S. Anterosuperior impingement of the shoulder as a result of pulley lesions: a prospective arthroscopic study. *J Shoulder Elbow Surg* 2004;13(01):5–12
- 22 Martetschläger F, Zampeli F, Tauber M, Habermeyer P. Lesions of the biceps pulley: a prospective study and classification update. *JSES Int* 2020;4(02):318–323
- 23 Castagna A, Mouhsine E, Conti M, et al. Chondral print on humeral head: an indirect sign of long head biceps tendon instability. *Knee Surg Sports Traumatol Arthrosc* 2007;15(05):645–648
- 24 Zappia M, Carfora M, Romano AM, et al. Sonography of chondral print on humeral head. *Skeletal Radiol* 2016;45(01):35–40
- 25 Schaeffeler C, Waldt S, Holzapfel K, et al. Lesions of the biceps pulley: diagnostic accuracy of MR arthrography of the shoulder and evaluation of previously described and new diagnostic signs. *Radiology* 2012;264(02):504–513
- 26 Armstrong A, Teeffey SA, Wu T, et al. The efficacy of ultrasound in the diagnosis of long head of the biceps tendon pathology. *J Shoulder Elbow Surg* 2006;15(01):7–11
- 27 Chan TW, Dalinka MK, Kneeland JB, Schervrot A. Biceps tendon dislocation: evaluation with MR imaging. *Radiology* 1991;179(03):649–652
- 28 Cervilla V, Schweitzer ME, Ho C, Motta A, Kerr R, Resnick D. Medial dislocation of the biceps brachii tendon: appearance at MR imaging. *Radiology* 1991;180(02):523–526
- 29 Nuelle CW, Stokes DC, Kuraki K, Crim JR, Sherman SL. Radiologic and histologic evaluation of proximal bicep pathology in patients with chronic biceps tendinopathy undergoing open subpectoral biceps tenodesis. *Arthroscopy* 2018;34(06):1790–1796
- 30 Buck FM, Grehn H, Hilbe M, Pfirmann CWA, Manzanell S, Hodler J. Degeneration of the long biceps tendon: comparison of MRI with gross anatomy and histology. *AJR Am J Roentgenol* 2009;193(05):1367–1375
- 31 Cheng NM, Pan WR, Vally F, Le Roux CM, Richardson MD. The arterial supply of the long head of biceps tendon: anatomical study with implications for tendon rupture. *Clin Anat* 2010;23(06):683–692
- 32 Gaskin CM, Anderson MW, Choudhri A, Diduch DR. Focal partial tears of the long head of the biceps brachii tendon at the entrance to the bicipital groove: MR imaging findings, surgical correlation, and clinical significance. *Skeletal Radiol* 2009;38(10):959–965
- 33 Sconfienza LM, Albano D, Messina C, et al. Ultrasound-guided percutaneous tenotomy of the long head of biceps tendon in patients with symptomatic complete rotator cuff tear: in vivo non-controlled prospective study. *J Clin Med* 2020;9(07):E2114
- 34 Sconfienza LM, Mauri G, Messina C, et al. Ultrasound-guided percutaneous tenotomy of biceps tendon: technical feasibility on cadavers. *Ultrasound Med Biol* 2016;42(10):2513–2517
- 35 Cho CH, Song KS, Kim BS, Kim DH, Lho YM. Biological aspect of pathophysiology for frozen shoulder. *BioMed Res Int* 2018;2018:7274517
- 36 Rodeo SA, Hannafin JA, Tom J, Warren RF, Wickiewicz TL. Immunolocalization of cytokines and their receptors in adhesive capsulitis of the shoulder. *J Orthop Res* 1997;15(03):427–436
- 37 Cole BJ, Rodeo SA, O'Brien SJ, et al. The anatomy and histology of the rotator interval capsule of the shoulder. *Clin Orthop Relat Res* 2001;(390):129–137
- 38 Omari A, Bunker TD. Open surgical release for frozen shoulder: surgical findings and results of the release. *J Shoulder Elbow Surg* 2001;10(04):353–357
- 39 Ozaki J, Nakagawa Y, Sakurai G, Tamai S. Recalcitrant chronic adhesive capsulitis of the shoulder. Role of contracture of the coracohumeral ligament and rotator interval in pathogenesis and treatment. *J Bone Joint Surg Am* 1989;71(10):1511–1515
- 40 Homsí C, Bordalo-Rodrigues M, da Silva JJ, Stump XMGRG. Ultrasound in adhesive capsulitis of the shoulder: is assessment of the coracohumeral ligament a valuable diagnostic tool? *Skeletal Radiol* 2006;35(09):673–678
- 41 Kanazawa K, Hagiwara Y, Kawai N, et al. Correlations of coracohumeral ligament and range of motion restriction in patients with recurrent anterior glenohumeral instability evaluated by magnetic resonance arthrography. *J Shoulder Elbow Surg* 2017;26(02):233–240
- 42 Lee SY, Park J, Song SW. Correlation of MR arthrographic findings and range of shoulder motions in patients with frozen shoulder. *AJR Am J Roentgenol* 2012;198(01):173–179
- 43 Hagiwara Y, Sekiguchi T, Ando A, et al. Effects of arthroscopic coracohumeral ligament release on range of motion for patients with frozen shoulder. *Open Orthop J* 2018;12:373–379
- 44 Eid A. Miniopen coracohumeral ligament release and manipulation for idiopathic frozen shoulder. *Int J Shoulder Surg* 2012;6(03):90–96
- 45 McKean D, Chung SL, Naudé RTW, et al. Elasticity of the coracohumeral ligament in patients with frozen shoulder following rotator interval injection: a case series. *J Ultrason* 2021;20(83):e300–e306
- 46 Wu CH, Chen WS, Wang TG. Elasticity of the coracohumeral ligament in patients with adhesive capsulitis of the shoulder. *Radiology* 2016;278(02):458–464
- 47 Wada T, Itoigawa Y, Yoshida K, Kawasaki T, Maruyama Y, Kaneko K. Increased stiffness of rotator cuff tendons in frozen shoulder on shear wave elastography. *J Ultrasound Med* 2020;39(01):89–97
- 48 Hand C, Clipsham K, Rees JL, Carr AJ. Long-term outcome of frozen shoulder. *J Shoulder Elbow Surg* 2008;17(02):231–236
- 49 Rangan A, Brealey SD, Keding A, et al; UK FROST Study Group. Management of adults with primary frozen shoulder in secondary care (UK FROST): a multicentre, pragmatic, three-arm, superiority randomised clinical trial. *Lancet* 2020;396(10256):977–989
- 50 Yoong P, Duffy S, McKean D, Hujairi NP, Mansour R, Teh JL. Targeted ultrasound-guided hydrodilatation via the rotator interval for adhesive capsulitis. *Skeletal Radiol* 2015;44(05):703–708
- 51 Prestgaard T, Wormgoor MEA, Haugen S, Harstad H, Mowinckel P, Brox JI. Ultrasound-guided intra-articular and rotator interval corticosteroid injections in adhesive capsulitis of the shoulder: a double-blind, sham-controlled randomized study. *Pain* 2015;156(09):1683–1691
- 52 Sun Y, Zhang P, Liu S, et al. Intra-articular steroid injection for frozen shoulder: a systematic review and meta-analysis of randomized controlled trials with trial sequential analysis. *Am J Sports Med* 2017;45(09):2171–2179

- 53 Sun Y, Liu S, Chen S, Chen J. The effect of corticosteroid injection into rotator interval for early frozen shoulder: a randomized controlled trial. *Am J Sports Med* 2018;46(03):663–670
- 54 Wang JC, Tsai PY, Hsu PC, et al. Ultrasound-guided hydrodilatation with triamcinolone acetonide for adhesive capsulitis: a randomized controlled trial comparing the posterior glenohumeral recess and the rotator cuff interval approaches. *Front Pharmacol* 2021;12:686139
- 55 McKean D, Yoong P, Brooks R, et al. Shoulder manipulation under targeted ultrasound-guided rotator interval block for adhesive capsulitis. *Skeletal Radiol* 2019;48(08):1269–1274
- 56 Song C, Song C, Li C. Outcome of manipulation under anesthesia with or without intra-articular steroid injection for treating frozen shoulder: a retrospective cohort study. *Medicine (Baltimore)* 2021;100(13):e23893
- 57 Pimenta M, Vassalou EE, Dimitri-Pinheiro S, Klontzas ME, Ramos I, Karantanas AH. Ultrasound-guided hydrodistension for adhesive capsulitis: is there any adjunct effect of immediate post-procedural manipulation over instructed physical therapy? *J Ultrasound Med* 2022 July 23 (Epub ahead of print)
- 58 O'Connell PW, Nuber GW, Mileski RA, Lautenschlager E. The contribution of the glenohumeral ligaments to anterior stability of the shoulder joint. *Am J Sports Med* 1990;18(06):579–584
- 59 Steinbach LS. MRI of shoulder instability. *Eur J Radiol* 2008;68(01):57–71
- 60 Vinson EN, Major NM, Higgins LD. Magnetic resonance imaging findings associated with surgically proven rotator interval lesions. *Skeletal Radiol* 2007;36(05):405–410