# World Journal of *Gastroenterology*

World J Gastroenterol 2021 October 28; 27(40): 6737-7004





Published by Baishideng Publishing Group Inc

WJG

# World Journal of VV01111 Juni Gastroenterology

# Contents

Weekly Volume 27 Number 40 October 28, 2021

# **FRONTIER**

Hepatocellular carcinoma risk after viral response in hepatitis C virus-advanced fibrosis: Who to screen 6737 and for how long?

Ahumada A, Rayón L, Usón C, Bañares R, Alonso Lopez S

# **OPINION REVIEW**

6750 Higher doses of ascorbic acid may have the potential to promote nutrient delivery via intestinal paracellular absorption

Sequeira IR

## **EVIDENCE REVIEW**

6757 Venous and arterial thromboembolism in patients with inflammatory bowel diseases Stadnicki A. Stadnicka I

#### **REVIEW**

- 6775 Understanding the immune response and the current landscape of immunotherapy in pancreatic cancer Ostios-Garcia L, Villamayor J, Garcia-Lorenzo E, Vinal D, Feliu J
- 6794 Artificial intelligence in gastroenterology: A state-of-the-art review Kröner PT, Engels MM, Glicksberg BS, Johnson KW, Mzaik O, van Hooft JE, Wallace MB, El-Serag HB, Krittanawong C

#### **MINIREVIEWS**

- 6825 Emerging artificial intelligence applications in liver magnetic resonance imaging Hill CE, Biasiolli L, Robson MD, Grau V, Pavlides M
- 6844 Role of human nucleoside transporters in pancreatic cancer and chemoresistance Carter CJ, Mekkawy AH, Morris DL
- 6861 Management of hepatitis B and C in special population Kulkarni AV, Duvvuru NR
- 6874 Endoscopic ultrasound-guided vascular interventions: Current insights and emerging techniques Mann R, Goyal H, Perisetti A, Chandan S, Inamdar S, Tharian B



Weekly Volume 27 Number 40 October 28, 2021

# **ORIGINAL ARTICLE**

# **Basic Study**

6888 Metabolomics of Fuzi-Gancao in CCl<sub>4</sub> induced acute liver injury and its regulatory effect on bile acid profile in rats

Wang MF, Zhao SS, Thapa DM, Song YL, Xiang Z

6908 Transforming growth factor beta-1 upregulates glucose transporter 1 and glycolysis through canonical and noncanonical pathways in hepatic stellate cells

Zhou MY, Cheng ML, Huang T, Hu RH, Zou GL, Li H, Zhang BF, Zhu JJ, Liu YM, Liu Y, Zhao XK

# **Retrospective Cohort Study**

6927 Serum hepatitis B core-related antigen as a surrogate marker of hepatitis B e antigen seroconversion in chronic hepatitis B

Chi XM, Wang XM, Wang ZF, Wu RH, Gao XZ, Xu HQ, Ding YH, Niu JQ

6939 Long-term follow-up of liver alveolar echinococcosis using echinococcosis multilocularis ultrasound classification

Schuhbaur J, Schweizer M, Philipp J, Schmidberger J, Schlingeloff P, Kratzer W

# **Observational Study**

6951 Hepatic and gastrointestinal disturbances in Egyptian patients infected with coronavirus disease 2019: A multicentre cohort study

Shousha HI, Afify S, Maher R, Asem N, Fouad E, Mostafa EF, Medhat MA, Abdalazeem A, Elmorsy H, Aziz MM, Mohammed RS, İbrahem M, Elgarem H, Omran D, Hassany M, Elsayed B, Abdelaziz AY, El Kassas M

6967 Factors affecting anxiety, depression, and self-care ability in patients who have undergone liver transplantation

Akbulut S, Ozer A, Saritas H, Yilmaz S

# **META-ANALYSIS**

6985 Prophylactic transcatheter arterial embolization reduces rebleeding in non-variceal upper gastrointestinal bleeding: A meta-analysis

Boros E, Sipos Z, Hegyi P, Teutsch B, Frim L, Váncsa S, Kiss S, Dembrovszky F, Oštarijaš E, Shawyer A, Erőss B

# LETTER TO THE EDITOR

7000 Gastrointestinal and hepatic involvement during COVID-19 pandemic: A focus on pediatric population and possible future implications

Sica R, Pennoni S, Penta L, Riccioni S, Di Cara G, Verrotti A



# Contents

Weekly Volume 27 Number 40 October 28, 2021

# **ABOUT COVER**

Editorial Board Member of World Journal of Gastroenterology, Pietro Fusaroli, MD, Associate Professor, Chief, Gastrointestinal Unit, University of Bologna at the Hospital of Imola, Via Montericco 4, Imola 40026, Italy. pietro.fusaroli@unibo.it

# **AIMS AND SCOPE**

The primary aim of World Journal of Gastroenterology (WJG, World J Gastroenterol) is to provide scholars and readers from various fields of gastroenterology and hepatology with a platform to publish high-quality basic and clinical research articles and communicate their research findings online. WIG mainly publishes articles reporting research results and findings obtained in the field of gastroenterology and hepatology and covering a wide range of topics including gastroenterology, hepatology, gastrointestinal endoscopy, gastrointestinal surgery, gastrointestinal oncology, and pediatric gastroenterology.

# **INDEXING/ABSTRACTING**

The WJG is now indexed in Current Contents<sup>®</sup>/Clinical Medicine, Science Citation Index Expanded (also known as SciSearch®), Journal Citation Reports®, Index Medicus, MEDLINE, PubMed, PubMed Central, and Scopus. The 2021 edition of Journal Citation Report® cites the 2020 impact factor (IF) for WJG as 5.742; Journal Citation Indicator: 0.79; IF without journal self cites: 5.590; 5-year IF: 5.044; Ranking: 28 among 92 journals in gastroenterology and hepatology; and Quartile category: Q2. The WJG's CiteScore for 2020 is 6.9 and Scopus CiteScore rank 2020: Gastroenterology is 19/136.

# **RESPONSIBLE EDITORS FOR THIS ISSUE**

Production Editor: Jia-Hui Li; Production Department Director: Yu-Jie Ma; Editorial Office Director: Ze-Mao Gong.

NAME OF JOURNAL	INSTRUCTIONS TO AUTHORS
World Journal of Gastroenterology	https://www.wjgnet.com/bpg/gerinfo/204
<b>ISSN</b>	GUIDELINES FOR ETHICS DOCUMENTS
ISSN 1007-9327 (print) ISSN 2219-2840 (online)	https://www.wjgnet.com/bpg/GerInfo/287
LAUNCH DATE	GUIDELINES FOR NON-NATIVE SPEAKERS OF ENGLISH
October 1, 1995	https://www.wjgnet.com/bpg/gerinfo/240
FREQUENCY	PUBLICATION ETHICS
Weekly	https://www.wjgnet.com/bpg/GerInfo/288
<b>EDITORS-IN-CHIEF</b>	PUBLICATION MISCONDUCT
Andrzej S Tarnawski, Subrata Ghosh	https://www.wjgnet.com/bpg/gerinfo/208
EDITORIAL BOARD MEMBERS	ARTICLE PROCESSING CHARGE
http://www.wjgnet.com/1007-9327/editorialboard.htm	https://www.wjgnet.com/bpg/gerinfo/242
PUBLICATION DATE	STEPS FOR SUBMITTING MANUSCRIPTS
October 28, 2021	https://www.wjgnet.com/bpg/GerInfo/239
COPYRIGHT	ONLINE SUBMISSION
© 2021 Baishideng Publishing Group Inc	https://www.f6publishing.com

© 2021 Baishideng Publishing Group Inc. All rights reserved. 7041 Koll Center Parkway, Suite 160, Pleasanton, CA 94566, USA E-mail: bpgoffice@wjgnet.com https://www.wjgnet.com



WŨ

# World Journal of Gastroenterology

Submit a Manuscript: https://www.f6publishing.com

World J Gastroenterol 2021 October 28; 27(40): 6939-6950

ISSN 1007-9327 (print) ISSN 2219-2840 (online)

DOI: 10.3748/wjg.v27.i40.6939

ORIGINAL ARTICLE

**Retrospective Cohort Study** 

# Long-term follow-up of liver alveolar echinococcosis using echinococcosis multilocularis ultrasound classification

Jasmin Schuhbaur, Melissa Schweizer, Jana Philipp, Julian Schmidberger, Patrycja Schlingeloff, Wolfgang Kratzer

**ORCID number:** Jasmin Schuhbaur 0000-0003-2284-9948: Melissa Schweizer 0000-0002-5826-942X; Jana Philipp 0000-0001-8091-1864; Julian Schmidberger 0000-0002-9960-9574; Patrycja Schlingeloff 0000-0003-3514-7347; Wolfgang Kratzer 0000-0002-9727-3843.

Author contributions: Kratzer W and Schuhbaur J planned and designed the study; The data were evaluated by Kratzer W and Schuhbaur J; all authors were involved in the interpretation of the results; Kratzer W, Schuhbaur J, Schmidberger J, Schlingeloff P, Schweizer M and Philipp J prepared the first draft; the statistical analysis was performed by Schmidberger J and Schlingeloff P; all authors read, amended, and approved the final version of the manuscript.

# Institutional review board

statement: The study was approved by the local ethics committee and conducted in accordance with the Declaration of Helsinki (ref. No. 166/13). Because of its retrospective design and pseudonymised evaluation of imaging, no ethics approval was necessary. All data were analysed anonymously.

Jasmin Schuhbaur, Melissa Schweizer, Jana Philipp, Julian Schmidberger, Patrycja Schlingeloff, Wolfgang Kratzer, Department of Internal Medicine I, University Hospital Ulm, Ulm 89081, Germany

Corresponding author: Wolfgang Kratzer, MD, Professor, Department of Internal Medicine I, University Hospital Ulm, Albert-Einstein-Allee 23, Ulm 89081, Germany. wolfgang.kratzer@uniklinik-ulm.de

# Abstract

# BACKGROUND

When *Echinococcus multilocularis* infects humans as a false intermediate host, alveolar echinococcosis (AE) usually manifests primarily intrahepatically and is initially asymptomatic. If the disease remains undiagnosed and untreated, progressive growth occurs, reminiscent of malignant tumours. The only curative therapy is complete resection, which is limited to localised stages, and palliative drug therapy is used otherwise. Consequently, early diagnosis and reliable detection of AE lesions are important. For this reason, abdominal ultrasonography, as the most common primary imaging for AE, relies on classification systems.

# AIM

To investigate how hepatic AE lesion sonomorphology changes over time in the Echinococcosis Multilocularis Ulm Classification (EMUC)-ultrasound (US) classification.

# **METHODS**

Based on data from Germany's national echinococcosis database, we evaluated clinical and US imaging data for 59 patients according to the AE case definition in our preliminary retrospective longitudinal study. There had to be at least two liver sonographies  $\geq$  6 mo apart,  $\geq$  1 hepatic AE lesion, and complete documentation in all US examinations. The minimum interval between two separately evaluated US examinations was 4 wk. The AE reference lesion was the largest hepatic AE lesion at the time of the first US examination. To classify the sonomorphologic pattern, we used EMUC-US. In addition to classifying the findings of the original US examiner, all reference lesions at each examination time point were assigned EMUC-US patterns in a blinded fashion by two investigators experienced in US diagnosis. Statistical analysis was performed using SAS version



WJG | https://www.wjgnet.com

### Informed consent statement:

Because of retrospective and anonymous character of this study, the need for informed consent was waived by the institutional review board.

Conflict-of-interest statement: The authors declare that they have no competing interests.

#### Data sharing statement: The

datasets used and analyzed during the current study are available from the corresponding author on reasonable request (wolfgang.kratzer@uniklinikulm.de).

STROBE statement: The authors have read the STROBE Statementchecklist of items, and the manuscript was prepared and revised according to the STROBE Statement-checklist of items.

Open-Access: This article is an open-access article that was selected by an in-house editor and fully peer-reviewed by external reviewers. It is distributed in accordance with the Creative Commons Attribution NonCommercial (CC BY-NC 4.0) license, which permits others to distribute, remix, adapt, build upon this work non-commercially, and license their derivative works on different terms, provided the original work is properly cited and the use is non-commercial. See: htt p://creativecommons.org/License s/by-nc/4.0/

Manuscript source: Unsolicited manuscript

Specialty type: Gastroenterology and hepatology

Country/Territory of origin: Germany

# Peer-review report's scientific quality classification

Grade A (Excellent): 0 Grade B (Very good): B Grade C (Good): 0 Grade D (Fair): 0 Grade E (Poor): 0

Received: July 20, 2021 Peer-review started: July 20, 2021

9.4 (SAS Institute Inc., Cary, NC, United Stated). *P* values < 0.05 were considered statistically significant.

# RESULTS

The preliminary study included 59 patients, 38 (64.5%) women and 21 (35.6%) men. The mean age at initial diagnosis was  $59.9 \pm 16.9$  years. At the time of initial ultrasonography, a hailstorm pattern was present in 42.4% (25/59) of cases, a hemangioma-like pattern in 16.9% (10/59), a pseudocystic pattern in 15.3% (9/59), and a metastasis-like pattern in 25.4% (15/59). For the hailstorm pattern, the average lesion size was  $67.4 \pm 26.3$  mm. The average lesion size was  $113.7 \pm 40.8$ mm with the pseudocystic pattern and  $83.5 \pm 27.3$  mm with the hemangioma-like pattern. An average lesion size of  $21.7 \pm 11.0$  mm was determined for the metastasis-like pattern. Although the sonomorphologic pattern remained unchanged in 84.7% (50/59) of AE reference lesions, 15.3% (9/59) showed a change over time. A change in pattern was seen exclusively for AE lesions initially classified as hemangioma-like or pseudocystic. A total of 70% (7/10) of AE lesions initially classified as hemangioma-like showed a relevant change in pattern over time, and 85.7% (6/7) of these were secondarily classified as having a hailstorm pattern, with the remainder (1/7; 14.3%) classified as having a pseudocystic pattern. A total of 22.2% (2/9) of AE lesions initially classified as pseudocystic showed a relevant change in pattern over time and were classified as having a hailstorm pattern. For AE lesions initially classified as having a hailstorm or metastatic pattern, no pattern change was evident. All patients with pattern change were on continuous drug therapy with albendazole.

# **CONCLUSION**

The sonomorphology of hepatic AE lesions may change over time. The hemangioma-like and pseudocystic patterns are affected.

**Key Words:** Alveolar echinococcosis; *Echinococcus multilocularis*; Ultrasonography; Sonomorphology; Pattern change

©The Author(s) 2021. Published by Baishideng Publishing Group Inc. All rights reserved.

**Core Tip:** Alveolar echinococcosis is potentially fatal. In approximately 98% of cases, it manifests in the liver, similar to a primary malignant or metastatic tumour. The sonomorphological appearance of the disease is varied and easily confused with other differential diagnoses. Sonography is the most important tool in diagnostics, but how the known patterns change over time is unclear. The evidence that certain sonographic patterns in particular change over time shows a possible evolutionary approach to the disease and may, in the long term, make lifelong drug therapy unnecessary in nonoperable patients when non-active stages can be clearly identified.

Citation: Schuhbaur J, Schweizer M, Philipp J, Schmidberger J, Schlingeloff P, Kratzer W. Long-term follow-up of liver alveolar echinococcosis using echinococcosis multilocularis ultrasound classification. World J Gastroenterol 2021; 27(40): 6939-6950 URL: https://www.wjgnet.com/1007-9327/full/v27/i40/6939.htm

DOI: https://dx.doi.org/10.3748/wjg.v27.i40.6939

# INTRODUCTION

Fox tapeworm disease (alveolar echinococcosis, AE) is a zoonotic disease caused by the larval stage of the cestode Echinococcus multilocularis, in which humans act as the major false intermediate host[1,2]. After a host accidentally ingests infectious worm eggs, the eggs penetrate the wall of the small intestine and usually first reach the liver, the most common primary site of AE in humans, Via the enterohepatic circulation[1,3, **4**].



P-Reviewer: Okasha HH S-Editor: Gao CC L-Editor: A P-Editor: Yu HG



AE is primarily asymptomatic and progressive in the therapy-naive state[5]. Only as the disease progresses do patients develop nonspecific symptoms, including abdominal tenderness or pain, jaundice, unwanted weight loss, and diffuse deterioration of general condition[6,7]. In Europe, the diagnosis of AE is usually made as an incidental finding in asymptomatic stages, and in China, diagnosis frequently is made in the setting of locally advanced growth with a complicated clinical course. Radical surgical resection of an AE lesion is considered the only potentially curative therapeutic option, followed by anthelmintic therapy for 2 years[8]. In case of an unresectable finding at diagnosis, long-term and often lifelong conservative medical therapy with benzimidazoles is required.

The high rate of advanced AE foci and inoperable disease at diagnosis underscore the need for early, definitive diagnosis. In clinical practice, B-scan ultrasonography is the most common primary imaging modality for evaluating nonspecific abdominal complaints and for the differential diagnostic assessment of hepatic incidentalomas[9].

The sonomorphology of hepatic AE foci is heterogeneous. The Echinococcosis Multilocularis Ulm Classification (EMUC)-ultrasound (US) classification, published in 2015, describes five sonomorphologic appearances of hepatic AE lesions and provides important guidance for their recognition and follow-up[10]. Five patterns are distinguished: hailstorm, hemangioma-like, pseudocystic, metastasis-like, and ossification. Conventional cross-sectional imaging [computed tomography (CT), magnetic resonance imaging (MRI)], with the appropriate classification schemes, is particularly useful for assessing spatial spread, potential infiltration of adjacent organs, and extrahepatic manifestations[11]. The gold standard for estimating parasitic activity is <sup>18</sup> FDG positron emission tomography (PET)[12,13]. Contrast-enhanced sonography of the liver also plays an increasing role in the evaluation of hepatic AE[14-16]. Available studies and analyses on the sonomorphology of AE have largely been cross-sectional, and we are not aware of any longitudinal studies assessing sonomorphology and a classification scheme for individual AE lesions.

The aim of our preliminary study is to investigate whether a change in pattern and size over time can be identified in patients with hepatic AE during follow-up, using the EMUC-US classification.

# MATERIALS AND METHODS

#### Ethics statement

The study was approved by the local ethics committee and conducted in accordance with the Declaration of Helsinki (ref. No. 166/13). Because of its retrospective design and pseudonymised evaluation of imaging, no ethics approval was necessary. All data were analysed anonymously.

#### Study collective

For our preliminary retrospective evaluation, we used the clinical and imaging data of the national Echinococcosis Database in Germany. A main prerequisite for inclusion was confirmed or probable AE disease according to the AE case definition "confirmed" or "probable" [5]. Other inclusion criteria were at least two liver sonographies performed over a period of at least 6 mo, the presence of at least one hepatic AE lesion at the time of US 1, and complete documentation of the AE lesion defined as the reference lesion at all further observation time points. In total, 59 patients with data included in the Echinococcosis Database Germany were included (Figure 1 and Table 1).

#### Parameter

Initially, a hepatic AE reference lesion was defined per patient; this was measured by the largest diameter (in mm) at the time of the first US examination (US 1). At each time point, the number of all hepatic AE lesions in each patient was documented. The reference lesion was evaluated according to its maximum diameter and its EMUC-US pattern classification[10]. In addition to the AE case definition ("confirmed", "probable", "possible"), the clinical data included the therapy (surgical, conservative). A surgical procedure resulted in study exclusion. All study patients received oral anthelmintic therapy, and the preparation, time of initiation of therapy, and daily medication dose were documented.

Zaishidena® WJG | https://www.wjgnet.com

	n (%)	mean ± SD
Number of patients	59 (100.0)	
Number of sonographies	244 (100.0)	
Sex		
Female	38 (64.5)	
Male	21 (35.6)	
AE case definition		
Confirmed	26 (44.1)	
Probable	33 (55.9)	
Age at first diagnosis (yr)		$59.9 \pm 16.9$
Age at initial ultrasound (yr)		$60.4 \pm 16.8$
Localisation of the reference lesion		
Right hepatic	34 (57.6)	
Left hepatic	19 (32.3)	
Bihepatic	6 (10.2)	
Number of AE lesions on US 1		
1	29 (49.2)	
2-5	28 (47.5)	
6-10	1 (1.7)	
> 10	1 (1.7)	
Lesion size according to EMUC-US pattern (mm)		65.6 ± 39.7
Hailstorm pattern		$67.4 \pm 26.3$
Pseudohemangioma-like pattern		83.5 ± 27.3
Pseudocystic pattern		$113.7\pm40.8$
Metastasis-like pattern		$21.7 \pm 11.0$
Drug therapy		
Initial albendazole	58 (98.3)	
Initial mebendazole	0 (0)	
Therapy change to mebendazole	2 (3.4)	
Continuous therapy	50 (86.2)	
Discontinuous therapy	8 (13.8)	
No therapy (rejection by patients)	1 (1.7)	

AE: Alveolar echinococcosis; US: Ultrasound.

#### US examinations and EMUC-US

All US examinations were performed using convex probes (C5-1 MHz, C9-1 MHz) with state-of-the-art US equipment (Aplio 500 Toshiba, Siemens S3000, Philips Epiqu 7, Philips IU22). The sonomorphology of the hepatic AE reference lesion was assigned to a pattern according to EMUC-US in each examination[10]. At each examination time point, three different examiners performed a pattern assignment of the reference lesion. The pattern assignment of examiner 1 was taken from the written documentation as the initial examiner. Investigators 2 and 3 performed follow-up of all US images relevant to the study in all included patients. The physicians who performed the follow-up were blinded to the initial examination and independently performed an EMUC-US assessment (Figure 2).

Baishideng® WJG | https://www.wjgnet.com



Figure 1 Flowchart illustrating case selection, including inclusion and exclusion criteria starting from the patient collective of the alveolar echinococcosis database in Germany. AE: Alveolar echinococcosis.

Pattern	Hailstorm pattern	Pseudocystic pattern	Hemangioma-like pattern	Ossification pattern	Metastasis-like pattern
Example					
Description	Unclear delimitability- irregular border- inhomogeneous pattern-echo rich texture-with/without sound shadows	Well demarcated, inhomogeneous/ irregular, non- vascularized, echo rich margin-centrally echo poor, inhomogeneous area, with partly echo rich signals- initial or after treatment with benzimidazole	Partially blurred demarcation, inhomogeneous to the surrounding liver tissue-portions of different echogenicity- differential -diagnostic partially thrombosed hemangioma	Circumscribed demarcated lesion with dorsal reverberant shadow-unifocal or multifocal appearance possible-differential diagnosis: Hepatolithiasis, echo-rich metastasis in rectal carcinoma	Low echo lesion- usually without halo- typical sign is a central echo rich structure-difficult differential diagnostic differentiat on from metastases of different primary tumors

Figure 2 Echinococcosis Multilocularis Ulm Classification-ultrasound.

#### Statistical analysis

We performed statistical analyses using SAS Version 9.4 (SAS Institute Inc., Cary, NC, United Stated). Descriptive analysis of the data was performed to obtain absolute and relative frequencies, as well as measures of central tendency and dispersion. Pearson's  $\chi^2$  and exact fisher tests were used to determine possible relationships and differences in the frequency distribution between dichotomous variables. Wilcoxon rank sum test was performed to determine differences between variables without a normal distribution. All tests were performed two-sided. The level of significance was set at  $\alpha = 0.05$ , and a P < 0.05 was considered to be statistically significant with a 5% probability of error.

#### **Biostatistics**

The statistical methods of this study were reviewed by Dr. Schmidberger J, MPH, Ph.D., from the Department of Internal Medicine I, University Hospital Ulm, Albert-Einstein-Allee 23, 89081 Ulm, Germany.

Beishidena® WJG https://www.wjgnet.com

# RESULTS

# Patient collective

The study included 59 patients, including 38 (64.5%) women and 21 (35.6%) men. The mean age at initial diagnosis was  $59.9 \pm 16.9$  years, with a mean age at first sonographic examination of 60.4 ± 16.8 years. A World Health Organization case definition of "confirmed" was present in 26 (44.1%) patients, and a case definition of "probable" was present in 33 (55.9%). The 59 included patients underwent a total of 244 US examinations for a mean of 4.1 sonographic examinations per patient (2-15  $\pm$ 2.1 US examinations). A total of 58/59 (98.3%) received initial benzimidazole therapy using albendazole (Tables 1 and 2).

#### Lesion sizes, localisation, and distribution of EMUC-US patterns

At the time of initial US, 42.4% (25/59) corresponded to the hailstorm pattern, 16.9% (10/59) to the hemangioma-like pattern, 15.3% (9/59) to the pseudocystic pattern, and 25.4% (15/59) to the metastasis-like pattern. None of the reference lesions were initially assigned to the ossification pattern. For those with the hailstorm pattern, the mean lesion size was  $67.4 \pm 26.3$  mm. The average lesion size with the pseudocystic pattern was  $113.7 \pm 40.8$  mm, and that of the hemangioma-like pattern was  $83.5 \pm 27.3$ mm. An average lesion size of  $21.7 \pm 11.0$  mm was determined for the metastasis-like pattern (Figure 3).

In 34/59 (57.6%) of patients, the reference echinococcosis-associated lesion was right hepatic, and in 19/59 (32.3%), it was left hepatic. Bihepatic involvement was identified in 6/59 (10.2%).

#### Change in EMUC-US patterns

Over the whole observation period, the predominant pattern of hepatic AE reference lesions according to EMUC-US remained unchanged in 50/59 (84.7%). In 9/59 (15.3%) of the findings, however, a change in sonomorphology was observed. Of the 10 reference lesions initially classified as hemangioma-like, 7/10 (70.0%) showed a relevant change in sonomorphologic criteria. Of these, 6/7 (85.7%) were assigned to the hailstorm pattern in subsequent US examinations, and 1/7 (14.3%) showed a change toward the pseudocystic pattern. Lesions initially classified as having a pseudocystic pattern showed a change to a hailstorm pattern over time in 2/9 (22.2%) of cases. In all cases of a change in the pattern of AE reference lesions over time, the patients had taken albendazole continuously through the observation period (Figures 4 and 5). For the metastatic pattern, there were no pattern changes over time, but an increase in the size of the central echo-rich laminar body was observed (Figure 6). The mean time from initial diagnosis of AE to a pattern change was  $24.2 \pm$ 35.6 mo.

#### Number of lesions and lesion size according to EMUC-US

The study further revealed statistically significant differences in the number of hepatic AE lesions among EMUC-US types (P < 0.05) (Table 2). There were further statistically significant differences in lesion size between the metastatic pattern compared to the hailstorm pattern (21.7  $\pm$  11.0 vs 67.4  $\pm$  26.3; P < 0.0001), the pseudocystic pattern (21.7  $\pm$  11.0 vs 113.7  $\pm$  40.8; P < 0.0001), and the hemangioma-like pattern (21.7  $\pm$  11.0 vs 83.5  $\pm$  27.3; *P* < 0.0001) (Table 3). In the 9/59 (15.3%) cases with morphologic change in the EMUC-US pattern, there was a nonsignificant size regrowth from the initial examination (88.8 ± 30.6 vs 71.9 ± 29.6; P = 0.1641). For the 7/9 (77.8%) cases initially classified as having a hemangioma-like pattern, the mean average lesion size was 81.4  $\pm$  29.4 mm initially vs 72.4  $\pm$  21.4 mm after the pattern change. For the 2/9 (22.2%) cases initially classified as having a pseudocystic pattern, the mean lesion size at initial examination was 114.5 ± 24.8 mm vs 70.0 ± 65.1 mm after the pattern change.

# DISCUSSION

Our work is the first preliminary longitudinal study tracking changes in sonomorphology during the follow-up of hepatic AE lesions using a sonomorphologic classification scheme. We found that the sonographic characteristics of individual subtypes of hepatic AE lesions change over time under anthelmintic therapy and exhibit size regrowth, resulting in a pattern classification that diverges from that assigned at the initial examination. A change in sonomorphology leading to pattern reclassification



Table 2 Number of hepatic alveolar echinococcosis reference lesions at the time of ultrasound 1, subdivided by EchinococcosisMultilocularis Ulm Classification-ultrasound classification				
Number of AE lesions US 1	n (%)	<i>P</i> value		
Hailstorm pattern ( <i>n</i> = 25)				
1	15 (60)	Reference	1.0000	0.4385
>1	10 (40)			
2-5	9 (36)	-		
6-10	1 (4)			
> 10	0 (0)			
Pseudohemangioma-like pattern ( $n = 10$	)			
1	6 (60)	1.0000	Reference	0.6284
>1	4 (40)			
2-5	4 (40)	-		
6-10	0 (0)			
> 10	0 (0)			
Pseudocystic pattern ( $n = 9$ )				
1	7 (77.8)	0.4385	0.6284	Reference
>1	2 (22.2)			
2-5	2 (22.2)	-		
6-10	0 (0)			
> 10	0 (0)			
Metastasis-like pattern ( $n = 15$ )				
1	1 (6.7)	0.0009	0.0068	0.0007
>1	14 (93.4)			
2-5	13 (86.7)	-		
6-10	0 (0)			
> 10	1 (6.7)			

AE: Alveolar echinococcosis; US: Ultrasound.

was seen for the hemangioma-like and pseudocystic patterns. A total of 70% of the reference lesions initially classified as hemangioma-like shifted to a different pattern classification. Of these, 85% were assigned to the hailstorm pattern and 15% to the pseudocystic pattern. A total of 22.2% (2/9) of the hepatic AE lesions initially described as pseudocystic were assigned to the hailstorm pattern during follow-up (Figures 5 and 7).

In agreement with our results, a Polish working group using the EMUC-US classification confirmed the hailstorm pattern as the most frequent[14]. However, a correlation between the sonographic EMUC-US patterns and the PNM (P = parasitic mass in the liver, N = involvement of neighbouring organs, and M = metastasis) scheme could not be demonstrated in this retrospective work[16]. In addition to the EMUC-US scheme, classification schemes are currently available for CT and MRI[11]. In a recent 39.8-mo follow-up study of our working group 72 patients on albendazole therapy with hepatic AE using the EMUC-CT classification, only one case had a pattern change reassignment from type IIIa (primarily cystoid) to type V (calcified). This result clearly contrasts with our current findings. To compare the different patterns of hepatic AE between the different imaging modalities, appropriate prospective comparative studies are necessary and as yet are unavailable. However, in a further retrospective study we compared EMUC-US and EMUC-CT, no clear assignment could be found for the sonographic hemangioma-like pattern in the EMUC-CT classification. In that study, the sonographic pseudocystic pattern could be



Table 3 Diameter of hepatic alveolar echinococcosis reference lesions at the time of ultrasound 1, subdivided by Echinococcosis Multilocularis Ulm Classification-ultrasound classification

	mean ± SD, min-max		P value
	EMUC-US	Hailstorm pattern ( <i>n</i> = 25)	
Pseudohemangioma-like pattern ( $n = 10$ )	83.5 ± 27.3, 44-121	67.4 ± 26.3, 12-124	0.1491
Pseudocystic pattern ( $n = 9$ )	113.7 ± 40.8, 54-198	67.4 ± 26.3, 12-124	0.0017
Metastasis-like pattern ( $n = 15$ )	21.7 ± 11.0, 7-44	67.4 ± 26.3, 12-124	< 0.0001
	EMUC-US	Pseudohemangioma-like pattern ( $n = 10$ )	
Pseudocystic pattern ( $n = 9$ )	113.7 ± 40.8, 54-198	83.5 ± 27.3, 44-121	0.1304
Metastasis-like pattern ( $n = 15$ )	21.7 ± 11.0, 7-44	83.5 ± 27.3, 44-121	< 0.0001
	EMUC-US	Pseudocystic pattern ( $n = 9$ )	
Metastasis-like pattern ( $n = 15$ )	$21.7 \pm 11.0, 7-44$	113.7 ± 40.8, 54-198	< 0.0001

EMUC-US: Echinococcosis Multilocularis Ulm Classification-ultrasound.

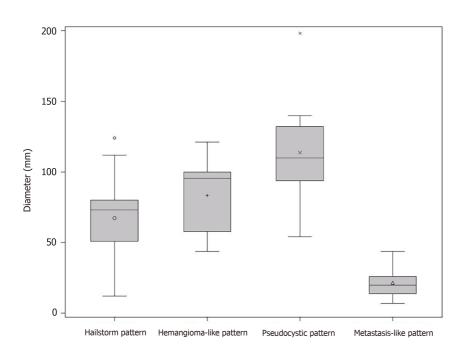

Figure 3 Diameter of hepatic alveolar echinococcosis reference lesion sorted by sonomorphological pattern analogous to Echinococcosis Multilocularis Ulm Classification-ultrasound classification.

predominantly classified as type I (diffuse-infiltrating) of the EMUC-CT classification. A study comparing MRI and PET-CT demonstrated an association between positron emission activity of hepatic AE lesions and microcysts[17]. A correlation between increased PET activity and calcifications could not be shown in this work[17]. This result contrasts with those of others results of our group who reported increased PET activity depending in particular on microcalcifications. The hailstorm pattern has significantly more calcifications than the hemangioma-like pattern, so these findings offer support for our hypothesis that a shift from hemangioma-like to hailstorm may indicate disease progression. In a recent retrospective study using the EMUC-CT classification in comparison to histology, a possible disease progression could be postulated for EMUC-CT patterns I-III[18]. In further confirmation of our hypothesis that the hemangioma-like pattern may represent an earlier disease stage, Zeng et al [19], using contrast-enhanced sonography with a four-type classification, visualised echo-rich masses corresponding to the EMUC-US hemangioma-like pattern.

The development of different manifestation patterns does not seem to be exclusively an expression of the temporal course of the disease, however, and appears to be



WJG | https://www.wjgnet.com

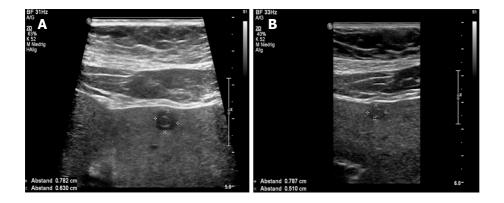

Figure 4 Hepatic alveolar echinococcosis reference lesion in segment II with pseudocystic pattern. A: Initially sharply delineated with individual centrally echo-rich portions; B: Through the disease course, more blurred delineation and increase of centrally echo-rich portions. The ultrasound images shown are from the current patient collective.

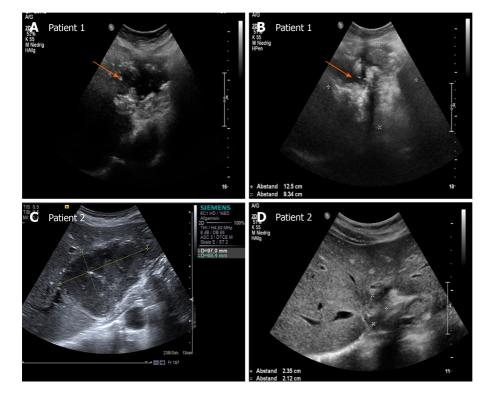

Figure 5 Hepatic alveolar echinococcosis reference lesions (arrow) in segment II/IVa/VIII (patient 1) and segment II/III (patient 2), respectively. A and C: initially classified as pseudocystic pattern (patient 1: A, patient 2: C); B and D: In the course of each case loss of the centrally echo-poor, liquid-impressive zone and increasing calcification structures, indicating a change in sonomorphology with a transition to a hailstorm pattern (patient 1: B; patient 2: D). The ultrasound images shown are from the current patient collective.

> significantly related to the immunological and constitutional state of the host/ misintermediate host (patient)[20]. In addition to the intraindividual immune response of the patient, one of the major difficulties in performing longitudinal imaging morphological studies is the apparent slow growth of the parasite with corresponding morphological changes in the liver. The use of international prospective database analysis studies could address this problem in the long term.

#### Limits of the study

The retrospective design of the preliminary cohort study must be seen as a limitation. It must also be taken into account that the number of cases in the individual EMUC-US patterns is very small, so that small effects may not be validly detected. Due to the sample size and study design, no calculation of interobserver variability between examiner 1 and examiner 2 and 3 was performed. Further prospective studies with larger numbers of cases, especially multicentre and international studies, are necessary

WJG https://www.wjgnet.com

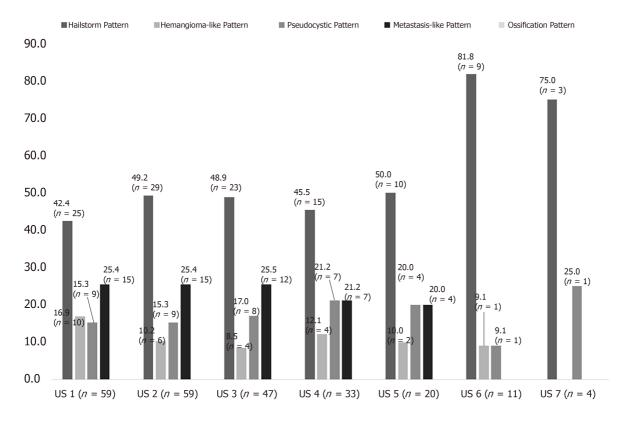

Figure 6 Predominant sonomorphological pattern of alveolar echinococcosis reference lesion subdivided according to Echinococcosis Multilocularis Ulm Classification-ultrasound classification, ultrasound 1 to ultrasound 7. US: Ultrasound.

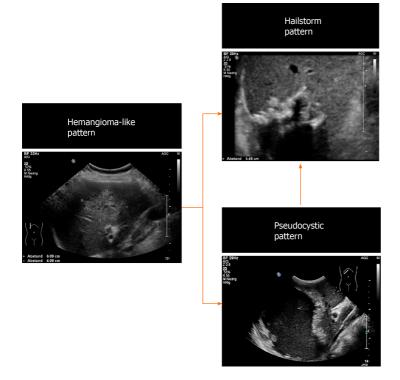

Figure 7 Potential pattern change over time.

to confirm the preliminary study results.

Zaishideng® WJG | https://www.wjgnet.com

### CONCLUSION

Our preliminary study demonstrates not only great heterogeneity in the sonomorphology of hepatic AE lesions at the initial diagnosis but also that sonomorphologic classification can change during disease progression.

# ARTICLE HIGHLIGHTS

#### Research background

Alveolar echinococcosis (AE) is a human parasitosis caused by Echinococcus multilocularis.

#### Research motivation

Early diagnosis of AE is important to initiate prompt therapy and improve patient prognosis. Abdominal ultrasonography is the most common primary imaging modality and allows for classification of hepatic lesion morphology.

#### Research objectives

We address the question of whether (and how) the sonomorphology of individual AE lesions can change over time.

#### Research methods

In our preliminary retrospective longitudinal study, based on data from the national echinococcosis database in Germany, we evaluated clinical and ultrasound (US) imaging data for 59 patients according to AE case definition of confirmed (n = 26) or probable (n = 33) AE. The AE reference lesion was the largest hepatic AE lesion at the time of the first US examination. We used the Echinococcosis Multilocularis Ulm Classification (EMUC)-US to classify the sonomorphologic pattern.

#### Research results

The study included 59 patients, 38 (64.5%) women and 21 (35.6%) men. The mean median age at initial diagnosis was  $59.9 \pm 16.9$  years. At the time of initial US, 42.4%(25/59) had a hailstorm pattern, 16.9% (10/59) had a pseudohemangioma-like pattern, 15.3% (9/59) had a pseudocystic pattern, and 25.4% (15/59) had a metastasis-like pattern. Although the sonomorphologic pattern remained unchanged in 84.7% (50/59) of the AE reference lesions, 15.3% (9/59) showed a pattern change over time. A change in pattern was seen exclusively for AE lesions initially classified as hemangioma-like or pseudocystic.

#### Research conclusions

The sonomorphology of hepatic AE lesions may change over time, particularly hemangioma-like and pseudocystic patterns.

#### Research perspectives

Further research should clarify whether the patterns evolve and change according to a sonomorphological evolution.

# ACKNOWLEDGEMENTS

Members of the Echinococcosis Working Group Ulm: Barth TFE, Baumann S, Fischer I, Graeter T, Henne-Bruns D, Hillenbrand A, Kratzer W, Schlingeloff P, Schmidberger J, and Shi R.

# REFERENCES

- Pawlowski ZS, Vuitton DA, Ammann RW, Kern P, Craig P; World Health Organization. WHO/OIE Manual on echinococcosis in humans and animals: a public health problem of global concern. Paris, France: World Organization for Animal Health, 2001
- 2 Eckert J, Deplazes P. Biological, epidemiological, and clinical aspects of echinococcosis, a zoonosis



of increasing concern. Clin Microbiol Rev 2004; 17: 107-135 [PMID: 14726458 DOI: 10.1128/CMR.17.1.107-135.2004]

- Kantarci M, Bayraktutan U, Karabulut N, Aydinli B, Ogul H, Yuce I, Calik M, Eren S, Atamanalp 3 SS, Oto A. Alveolar echinococcosis: spectrum of findings at cross-sectional imaging. Radiographics 2012; 32: 2053-2070 [PMID: 23150858 DOI: 10.1148/rg.327125708]
- Polat P, Kantarci M, Alper F, Suma S, Koruyucu MB, Okur A. Hydatid disease from head to toe. 4 Radiographics 2003; 23: 475-94; quiz 536 [PMID: 12640161 DOI: 10.1148/rg.232025704]
- 5 Brunetti E, Kern P, Vuitton DA; Writing Panel for the WHO-IWGE. Expert consensus for the diagnosis and treatment of cystic and alveolar echinococcosis in humans. Acta Trop 2010; 114: 1-16 [PMID: 19931502 DOI: 10.1016/j.actatropica.2009.11.001]
- Vuitton DA, Azizi A, Richou C, Vuitton L, Blagosklonov O, Delabrousse E, Mantion GA, Bresson-Hadni S. Current interventional strategy for the treatment of hepatic alveolar echinococcosis. Expert Rev Anti Infect Ther 2016; 14: 1179-1194 [PMID: 27686694 DOI: 10.1080/14787210.2016.1240030]
- 7 Wen H, Vuitton L, Tuxun T, Li J, Vuitton DA, Zhang W, McManus DP. Echinococcosis: Advances in the 21st Century. Clin Microbiol Rev 2019; 32 [PMID: 30760475 DOI: 10.1128/CMR.00075-18]
- 8 Yang C, He J, Yang X, Wang W. Surgical approaches for definitive treatment of hepatic alveolar echinococcosis: results of a survey in 178 patients. Parasitology 2019; 146: 1414-1420 [PMID: 31267889 DOI: 10.1017/S0031182019000891]
- 9 Liu W, Delabrousse É, Blagosklonov O, Wang J, Zeng H, Jiang Y, Qin Y, Vuitton DA, Wen H. Innovation in hepatic alveolar echinococcosis imaging: best use of old tools, and necessary evaluation of new ones. Parasite 2014; 21: 74 [PMID: 25531446 DOI: 10.1051/parasite/2014072]
- Kratzer W, Gruener B, Kaltenbach TE, Ansari-Bitzenberger S, Kern P, Fuchs M, Mason RA, Barth 10 TF, Haenle MM, Hillenbrand A, Oeztuerk S, Graeter T. Proposal of an ultrasonographic classification for hepatic alveolar echinococcosis: Echinococcosis multilocularis Ulm classification-ultrasound. World J Gastroenterol 2015; 21: 12392-12402 [PMID: 26604646 DOI: 10.3748/wjg.v21.i43.12392]
- Kodama Y, Fujita N, Shimizu T, Endo H, Nambu T, Sato N, Todo S, Miyasaka K. Alveolar 11 echinococcosis: MR findings in the liver. Radiology 2003; 228: 172-177 [PMID: 12750459 DOI: 10.1148/radiol.2281020323
- 12 Brumpt E, Blagosklonov O, Calame P, Bresson-Hadni S, Vuitton DA, Delabrousse E. AE hepatic lesions: correlation between calcifications at CT and FDG-PET/CT metabolic activity. Infection 2019; 47: 955-960 [PMID: 31165442 DOI: 10.1007/s15010-019-01328-z]
- Yangdan CR, Wang C, Zhang LQ, Ren B, Fan HN, Lu MD. Recent advances in ultrasound in the 13 diagnosis and evaluation of the activity of hepatic alveolar echinococcosis. Parasitol Res 2021; 120: 3077-3082 [PMID: 34370071 DOI: 10.1007/s00436-021-07262-0]
- 14 Cai D, Li Y, Jiang Y, Wang H, Wang X, Song B. The role of contrast-enhanced ultrasound in the diagnosis of hepatic alveolar echinococcosis. Medicine (Baltimore) 2019; 98: e14325 [PMID: 30702614 DOI: 10.1097/MD.0000000000143251
- Wa ZC, Du T, Li XF, Xu HQ, Suo-Ang QC, Chen LD, Hu HT, Wang W, Lu MD. Differential 15 diagnosis between hepatic alveolar echinococcosis and intrahepatic cholangiocarcinoma with conventional ultrasound and contrast-enhanced ultrasound. BMC Med Imaging 2020; 20: 101 [PMID: 32854653 DOI: 10.1186/s12880-020-00499-8]
- Sulima M, Nahorski W, Gorycki T, Wołyniec W, Wąż P, Felczak-Korzybska I, Szostakowska B, 16 Sikorska K. Ultrasound images in hepatic alveolar echinococcosis and clinical stage of the disease. Adv Med Sci 2019; 64: 324-330 [PMID: 31003201 DOI: 10.1016/j.advms.2019.04.002]
- Azizi A, Blagosklonov O, Lounis A, Berthet L, Vuitton DA, Bresson-Hadni S, Delabrousse E. 17 Alveolar echinococcosis: correlation between hepatic MRI findings and FDG-PET/CT metabolic activity. Abdom Imaging 2015; 40: 56-63 [PMID: 24970734 DOI: 10.1007/s00261-014-0183-0]
- 18 Grimm J, Beck A, Nell J, Schmidberger J, Hillenbrand A, Beer AJ, Dezsényi B, Shi R, Beer M, Kern P, Henne-Bruns D, Kratzer W, Moller P, Barth TF, Gruener B, Graeter T. Combining Computed Tomography and Histology Leads to an Evolutionary Concept of Hepatic Alveolar Echinococcosis. Pathogens 2020; 9 [PMID: 32759781 DOI: 10.3390/pathogens9080634]
- Zeng H, Wang J, Xie W, Liu W, Wen H. Assessment of early hepatic echinococcus multilocularis 19 infection in rats with real-time contrast-enhanced ultrasonography. Ultrasound Med Biol 2012; 38: 1982-1988 [PMID: 22929653 DOI: 10.1016/j.ultrasmedbio.2012.07.007]
- Deplazes P, Grimm F, Sydler T, Tanner I, Kapel CM. Experimental alveolar echinococcosis in pigs, 20 lesion development and serological follow up. Vet Parasitol 2005; 130: 213-222 [PMID: 15869842 DOI: 10.1016/j.vetpar.2005.03.034]



WJG https://www.wjgnet.com



# Published by Baishideng Publishing Group Inc 7041 Koll Center Parkway, Suite 160, Pleasanton, CA 94566, USA Telephone: +1-925-3991568 E-mail: bpgoffice@wjgnet.com Help Desk: https://www.f6publishing.com/helpdesk https://www.wjgnet.com

