# World Journal of *Clinical Cases*

World J Clin Cases 2021 August 16; 9(23): 6582-6963





Published by Baishideng Publishing Group Inc

W T C C World Journal of Clinical Cases

#### Contents

#### Thrice Monthly Volume 9 Number 23 August 16, 2021

#### **OPINION REVIEW**

	REVIEW							
	Pérez Lara FJ, Jimenez Martinez MB, Pozo Muñoz F, Fontalba Navas A, Garcia Cisneros R, Garcia Larrosa MJ, Garcia Delgado I, Callejon Gil MDM							
6582	COVID-19 pandemic, as experienced in the surgical service of a district hospital in Spain							

6591 Beta-carotene and its protective effect on gastric cancer

Chen QH, Wu BK, Pan D, Sang LX, Chang B

Liver transplantation during global COVID-19 pandemic 6608

> Alfishawy M, Nso N, Nassar M, Ariyaratnam J, Bhuiyan S, Siddiqui RS, Li M, Chung H, Al Balakosy A, Alqassieh A, Fülöp T, Rizzo V, Daoud A, Soliman KM

6624 Nonalcoholic fatty pancreas disease: An emerging clinical challenge

Zhang CL, Wang JJ, Li JN, Yang Y

#### **MINIREVIEWS**

6639 Novel mechanism of hepatobiliary system damage and immunoglobulin G4 elevation caused by Clonorchis sinensis infection

Zhang XH, Huang D, Li YL, Chang B

6654 Intestinal microbiota participates in nonalcoholic fatty liver disease progression by affecting intestinal homeostasis

Zhang Y, Li JX, Zhang Y, Wang YL

- 6663 Theory and reality of antivirals against SARS-CoV-2 Zhao B, Yang TF, Zheng R
- 6674 Acute acalculous cholecystitis due to infectious causes Markaki I, Konsoula A, Markaki L, Spernovasilis N, Papadakis M

#### **ORIGINAL ARTICLE**

#### **Case Control Study**

Innate immunity - the hallmark of Helicobacter pylori infection in pediatric chronic gastritis 6686 Meliţ LE, Mărginean CO, Săsăran MO, Mocan S, Ghiga DV, Bogliş A, Duicu C

#### **Retrospective Study**

Effects on newborns of applying bupivacaine combined with different doses of fentanyl for cesarean 6698 section

Wang Y, Liu WX, Zhou XH, Yang M, Liu X, Zhang Y, Hai KR, Ye QS



World Journal of Clinica Contents			
conter	Thrice Monthly Volume 9 Number 23 August 16, 202		
6705	Awake fiberoptic intubation and use of bronchial blockers in ankylosing spondylitis patients		
	Yang SZ, Huang SS, Yi WB, Lv WW, Li L, Qi F		
6717	Efficacy of different antibiotics in treatment of children with respiratory mycoplasma infection		
	Zhang MY, Zhao Y, Liu JF, Liu GP, Zhang RY, Wang LM		
6725	Expression of caspase-3 and hypoxia inducible factor $1\alpha$ in hepatocellular carcinoma complicated be hemorrhage and necrosis		
	Liang H, Wu JG, Wang F, Chen BX, Zou ST, Wang C, Luo SW		
6734	Increased morbidity and mortality of hepatocellular carcinoma patients in lower cost of living areas		
	Sempokuya T, Patel KP, Azawi M, Ma J, Wong LL		
	SYSTEMATIC REVIEWS		
6747	Safety of pancreatic surgery with special reference to antithrombotic therapy: A systematic review of the literature		
	Fujikawa T, Naito S		
6759	What paradigm shifts occurred in the management of acute diverticulitis during the COVID-19 pandemi A scoping review		
	Gallo G, Ortenzi M, Grossi U, Di Tanna GL, Pata F, Guerrieri M, Sammarco G, Di Saverio S		
	CASE REPORT		
6768	Pylephlebitis – a rare complication of a fish bone migration mimicking metastatic pancreatic cancer: case report		
	Bezerra S, França NJ, Mineiro F, Capela G, Duarte C, Mendes AR		
6775	Solitary seminal vesicle metastasis from ileal adenocarcinoma presenting with hematospermia: A cas		
	Cheng XB, Lu ZQ, Lam W, Yiu MK, Li JS		
6781	Hepatic abscess caused by esophageal foreign body misdiagnosed as cystadenocarcinoma by magnet resonance imaging: A case report		
	Pan W, Lin LJ, Meng ZW, Cai XR, Chen YL		
6789	2+0 CYP21A2 deletion carrier – a limitation of the genetic testing and counseling: A case report		
	Xi N, Song X, Wang XY, Qin SF, He GN, Sun LL, Chen XM		
6798	Psoriasis treatment using minimally manipulated umbilical cord-derived mesenchymal stem cells: A carreport		
	Ahn H, Lee SY, Jung WJ, Pi J, Lee KH		
6804	Double intussusception in a teenage child with Peutz-Jeghers syndrome: A case report		
0001			



World Journal of Clinical Cases					
Conter	nts Thrice Monthly Volume 9 Number 23 August 16, 2021				
6810	Nedaplatin-induced syndrome of inappropriate secretion of antidiuretic hormone: A case report and review of the literature				
	Tian L, He LY, Zhang HZ				
6816	Nasal metastases from neuroblastoma-a rare entity: Two case reports				
	Zhang Y, Guan WB, Wang RF, Yu WW, Jiang RQ, Liu Y, Wang LF, Wang J				
6824	Nocardiosis with diffuse involvement of the pleura: A case report				
	Wang P, Yi ML, Zhang CZ				
6832	Prenatal diagnosis of triphalangeal thumb-polysyndactyly syndrome by ultrasonography combined with genetic testing: A case report				
	Zhang SJ, Lin HB, Jiang QX, He SZ, Lyu GR				
6839	Blue LED as a new treatment to vaginal stenosis due pelvic radiotherapy: Two case reports				
	Barros D, Alvares C, Alencar T, Baqueiro P, Marianno A, Alves R, Lenzi J, Rezende LF, Lordelo P				
6846	Diverse microbiota in palatal radicular groove analyzed by Illumina sequencing: Four case reports				
	Tan XL, Chen X, Fu YJ, Ye L, Zhang L, Huang DM				
6858	Autism with dysphasia accompanied by mental retardation caused by <i>FOXP1</i> exon deletion: A case report				
0000	Lin SZ, Zhou XY, Wang WQ, Jiang K				
6867	FGFR2-TSC22D1, a novel FGFR2 fusion gene identified in a patient with colorectal cancer: A case report				
	Kao XM, Zhu X, Zhang JL, Chen SQ, Fan CG				
6872	Trismus originating from rare fungal myositis in pterygoid muscles: A case report				
	Bi L, Wei D, Wang B, He JF, Zhu HY, Wang HM				
6879	Retroperitoneal laparoscopic partial nephrectomy for unilateral synchronous multifocal renal carcinoma with different pathological types: A case report				
	Xiao YM, Yang SK, Wang Y, Mao D, Duan FL, Zhou SK				
6886	Diffuse large B cell lymphoma originating from the maxillary sinus with skin metastases: A case report and review of literature				
	Usuda D, Izumida T, Terada N, Sangen R, Higashikawa T, Sekiguchi S, Tanaka R, Suzuki M, Hotchi Y, Shimozawa S, Tokunaga S, Osugi I, Katou R, Ito S, Asako S, Takagi Y, Mishima K, Kondo A, Mizuno K, Takami H, Komatsu T, Oba J, Nomura T, Sugita M, Kasamaki Y				
6900	Manifestation of acute peritonitis and pneumonedema in scrub typhus without eschar: A case report				
	Zhou XL, Ye QL, Chen JQ, Li W, Dong HJ				
6907	Uterine tumor resembling an ovarian sex cord tumor: A case report and review of literature				
	Zhou FF, He YT, Li Y, Zhang M, Chen FH				
6916	Dopamine agonist responsive burning mouth syndrome: Report of eight cases				
	Du QC, Ge YY, Xiao WL, Wang WF				



Conton	World Journal of Clinical Cases
Conten	Thrice Monthly Volume 9 Number 23 August 16, 2021
6922	Complete withdrawal of glucocorticoids after dupilumab therapy in allergic bronchopulmonary aspergillosis: A case report
	Nishimura T, Okano T, Naito M, Tsuji C, Iwanaka S, Sakakura Y, Yasuma T, Fujimoto H, D'Alessandro-Gabazza CN, Oomoto Y, Kobayashi T, Gabazza EC, Ibata H
6929	Sirolimus treatment for neonate with blue rubber bleb nevus syndrome: A case report
	Yang SS, Yang M, Yue XJ, Tou JF
6935	Combined thoracoscopic and laparoscopic approach to remove a large retroperitoneal compound paraganglioma: A case report
	Liu C, Wen J, Li HZ, Ji ZG
6943	Menetrier's disease and differential diagnosis: A case report
	Wang HH, Zhao CC, Wang XL, Cheng ZN, Xie ZY
6950	Post-salpingectomy interstitial heterotopic pregnancy after <i>in vitro</i> fertilization and embryo transfer: A case report
	Wang Q, Pan XL, Qi XR
6956	Ulnar nerve injury associated with displaced distal radius fracture: Two case reports
	Yang JJ, Qu W, Wu YX, Jiang HJ



#### Contents

Thrice Monthly Volume 9 Number 23 August 16, 2021

#### **ABOUT COVER**

Editorial Board Member of World Journal of Clinical Cases, Luigi Valentino Berra, MD, Assistant Professor, Neurosurgeon, Department of Neurosurgery, Policlinico Umberto I - Sapienza Università di Roma, Roma 00161, Italy. luigivbe@tin.it

#### **AIMS AND SCOPE**

The primary aim of World Journal of Clinical Cases (WJCC, World J Clin Cases) is to provide scholars and readers from various fields of clinical medicine with a platform to publish high-quality clinical research articles and communicate their research findings online.

WJCC mainly publishes articles reporting research results and findings obtained in the field of clinical medicine and covering a wide range of topics, including case control studies, retrospective cohort studies, retrospective studies, clinical trials studies, observational studies, prospective studies, randomized controlled trials, randomized clinical trials, systematic reviews, meta-analysis, and case reports.

#### **INDEXING/ABSTRACTING**

The WJCC is now indexed in Science Citation Index Expanded (also known as SciSearch®), Journal Citation Reports/Science Edition, Scopus, PubMed, and PubMed Central. The 2021 Edition of Journal Citation Reports® cites the 2020 impact factor (IF) for WJCC as 1.337; IF without journal self cites: 1.301; 5-year IF: 1.742; Journal Citation Indicator: 0.33; Ranking: 119 among 169 journals in medicine, general and internal; and Quartile category: Q3. The WJCC's CiteScore for 2020 is 0.8 and Scopus CiteScore rank 2020: General Medicine is 493/793.

#### **RESPONSIBLE EDITORS FOR THIS ISSUE**

Production Editor: Jia-Hui Li; Production Department Director: Xiang Li; Editorial Office Director: Jin-Lei Wang,

NAME OF JOURNAL	INSTRUCTIONS TO AUTHORS
World Journal of Clinical Cases	https://www.wjgnet.com/bpg/gerinfo/204
<b>ISSN</b>	GUIDELINES FOR ETHICS DOCUMENTS
ISSN 2307-8960 (online)	https://www.wjgnet.com/bpg/GerInfo/287
LAUNCH DATE	GUIDELINES FOR NON-NATIVE SPEAKERS OF ENGLISH
April 16, 2013	https://www.wjgnet.com/bpg/gerinfo/240
FREQUENCY	PUBLICATION ETHICS
Thrice Monthly	https://www.wjgnet.com/bpg/GerInfo/288
<b>EDITORS-IN-CHIEF</b>	PUBLICATION MISCONDUCT
Dennis A Bloomfield, Sandro Vento, Bao-Gan Peng	https://www.wjgnet.com/bpg/gerinfo/208
EDITORIAL BOARD MEMBERS	ARTICLE PROCESSING CHARGE
https://www.wjgnet.com/2307-8960/editorialboard.htm	https://www.wignet.com/bpg/gerinfo/242
PUBLICATION DATE August 16, 2021	STEPS FOR SUBMITTING MANUSCRIPTS https://www.wjgnet.com/bpg/GerInfo/239
COPYRIGHT	ONLINE SUBMISSION
© 2021 Baishideng Publishing Group Inc	https://www.f6publishing.com

© 2021 Baishideng Publishing Group Inc. All rights reserved. 7041 Koll Center Parkway, Suite 160, Pleasanton, CA 94566, USA E-mail: bpgoffice@wjgnet.com https://www.wjgnet.com



W J C C World Journal of Clinical Cases

# World Journal of

Submit a Manuscript: https://www.f6publishing.com

World J Clin Cases 2021 August 16; 9(23): 6846-6857

DOI: 10.12998/wjcc.v9.i23.6846

ISSN 2307-8960 (online)

CASE REPORT

## Diverse microbiota in palatal radicular groove analyzed by Illumina sequencing: Four case reports

Xue-Lian Tan, Xuan Chen, Yu-Jie Fu, Ling Ye, Lan Zhang, Ding-Ming Huang

ORCID number: Xue-Lian Tan 0000-0001-9259-7999; Xuan Chen 0000-0002-5147-0593; Yu-Jie Fu 0000-0002-5626-4270; Ling Ye 0000-0001-5469-0017; Lan Zhang 0000-0002-9714-999X; Ding-Ming Huang 0000-0002-0779-5729.

Author contributions: Tan XL

designed and carried out the experiments, analyzed the results, and wrote the manuscript; Chen X analyzed the results and wrote the manuscript; Fu YJ helped carry out the experiments and analyzed the results; Ye L, and Zhang L revised this manuscript; Huang DM designed the experiments and critically revised this manuscript; All authors approved the manuscript and are responsible for all aspects of the work.

Supported by National Natural Science Foundation of China, No. 82001037; and the Research and Develop Program, West China Hospital of Stomatology, Sichuan University, No. RD-02-202007.

Informed consent statement:

Informed written consent was obtained from the patients for publication of this report and any accompanying images.

Conflict-of-interest statement: The authors declare that they have no conflict of interest.

Xue-Lian Tan, Xuan Chen, Yu-Jie Fu, Ling Ye, Lan Zhang, Ding-Ming Huang, State Key Laboratory of Oral Diseases & National Clinical Research Center for Oral Diseases & Department of Operative Dentistry and Endodontics West China Hospital of Stomatology, Sichuan University, Chengdu 610041, Sichuan Province, China

Corresponding author: Ding-Ming Huang, PhD, Professor, State Key Laboratory of Oral Diseases & National Clinical Research Center for Oral Diseases & Department of Operative Dentistry and Endodontics West China Hospital of Stomatology, Sichuan University, No. 14 3rd Section, Renmin South Road, Chengdu 610041, Sichuan Province, China. dingminghuang@163.com

#### Abstract

#### BACKGROUND

A palatal radicular groove is an unusual developmental deformity of the tooth, which may serve as a channel linking the periodontal and periapical inflammation, and yet no literature could be obtained analyzing microbiota within the palatal radicular grooves.

#### CASE SUMMARY

Four patients diagnosed with palatal radicular groove and concomitant periodontal-endodontic deformity in permanent maxillary lateral incisors were enrolled in this work. Twelve bacterial samples from 4 patients were collected from different parts of the palatal radicular groove during intentional replantation surgery. Illumina sequencing was performed to analyze the taxonomical composition and microbiome structure inside the palatal grooves, and 1162 operational taxonomic units were obtained. The phyla of *Firmicutes* and *Proteo*bacteria predominated in most of the samples. An unknown genus from the Bacillaceae family, Lactococcus, and Porphyromonas were the most abundant genera identified. There was no difference in the microbiota richness and diversity in three sections of the groove.

#### **CONCLUSION**

The unique ecological niches inside the palatal grooves harbored bacterial communities that shared some component features of both the endodontic and periodontal infections. The existence of palatal groove may play an interaction bridge between the root apex and tooth cervix and thus impair the outcome of traditional therapeutic methods such as root canal treatment and periodontal management.



#### CARE Checklist (2016) statement:

The authors have read the CARE Checklist (2016), and the manuscript was prepared and revised according to the CARE Checklist (2016).

Open-Access: This article is an open-access article that was selected by an in-house editor and fully peer-reviewed by external reviewers. It is distributed in accordance with the Creative Commons Attribution NonCommercial (CC BY-NC 4.0) license, which permits others to distribute, remix, adapt, build upon this work non-commercially, and license their derivative works on different terms, provided the original work is properly cited and the use is non-commercial. See: htt p://creativecommons.org/License s/by-nc/4.0/

Manuscript source: Unsolicited manuscript

Specialty type: Medicine, research and experimental

Country/Territory of origin: China

#### Peer-review report's scientific quality classification

Grade A (Excellent): 0 Grade B (Very good): B, B Grade C (Good): 0 Grade D (Fair): 0 Grade E (Poor): 0

Received: April 14, 2021 Peer-review started: April 14, 2021 First decision: May 11, 2021 Revised: May 24, 2021 Accepted: June 4, 2021 Article in press: June 4, 2021 Published online: August 16, 2021

P-Reviewer: Ferreira GSA, Liakina

S-Editor: Fan JR L-Editor: Filipodia P-Editor: Zhang YL



Key Words: Palatal radicular groove; High-throughput sequencing; Microbiota composition; Taxonomy; Endodontic-periodontal infection; Case report

©The Author(s) 2021. Published by Baishideng Publishing Group Inc. All rights reserved.

**Core Tip:** Microbial communities dwelling in the palatal grooves are as complex as those related to endodontic and periodontal infections. The existence of palatal groove may bridge interactions between the root apex and dental cervix and thus impair the outcome of traditional therapeutic methods such as root canal treatment and periodontal management.

Citation: Tan XL, Chen X, Fu YJ, Ye L, Zhang L, Huang DM. Diverse microbiota in palatal radicular groove analyzed by Illumina sequencing: Four case reports. World J Clin Cases 2021; 9(23): 6846-6857

URL: https://www.wjgnet.com/2307-8960/full/v9/i23/6846.htm DOI: https://dx.doi.org/10.12998/wjcc.v9.i23.6846

#### INTRODUCTION

A palatal radicular groove is an unusual developmental deformity of the tooth, with the groove usually starting near the cingulum of the incisor, running apically, and terminating at various lengths along the root[1]. The existence of palatal grooves is rare, with a prevalence ranging from 2.8%-8.5% [2]. According to previous studies, palatal grooves can be classified into three types based on the depths of grooves generated *via* cone-beam computed tomographic scanning[3,4]. Type I represents the shallowest grooves, while types II and III of palatal grooves can extrude and affect the relevant shape of the root canal, thus increasing the difficulty of root canal therapy as well as providing extra ecological niches for potential oral pathogens. When encountering beneficial dysbiosis environment in the local area, bacterial inhabitants in these niches tend to invade alongside the groove[5], which may damage the periodontal tissues, generate localized and deep periodontal pocket extending along the palatal groove and consequently cause root surface and root canal infections including pulp necrosis and/or apical periodontitis, and finally present the concomitant periodontalendodontic deformity.

Due to the close relationship between the microbiota existing on the root surface and the local inflammation around the palatal groove, a comprehensive understanding of the etiology and pathogenesis of the bacterial community composition inside the palatal grooves may be helpful in developing effective prevention and successful treatment strategies for palatal grooves concomitant to periodontal-endodontic deformity[6,7]. Studies on apex microbiome have shown that the apical region of the root canal system drives a more diverse and obligated anaerobe community than the coronal region due to the complex anatomic structures on the apical end and the sharp reduction of oxygen and nutrient gradients from fresh to protein-rich regions[6,8]. It has also been reported that the microbial community presenting in combined endodontic-periodontal lesions is complex and more diverse than previously thought [9]. It is also the case with palatal radicular grooves in terms of structural complexity such as the depths of the groove and periodontal pocket are highly variable in different clinical cases[3,5]. Thus, it is reasonable to extrapolate that the microbial community may be subject to various changes of the palatal grooves. However, the exact etiology of palatal radicular grooves and the difference of microbiota composition between the apex zone and palatal groove are not fully understood yet[10,11].

Recently, emerging molecular genetic techniques, such as high-throughput sequencing technologies, gradually became the optimal methods to comprehensively characterize microbiota from human ecological niches. This will aid in better understanding of the role of prokaryotes in the pathogenesis of infectious diseases in the oral cavity [9,12].

In this case report, we uncovered the highly polymicrobial communities in the palatal radicular groove samples associated with periodontal-endodontic lesions utilizing the Illumina MiSeq sequencing technology to analyze the microbial compos-

itions inside the palatal grooves to initially provide evidence for unveiling the potential etiology and pathogenesis of these polymicrobial communities as well as reference for optional therapeutic strategy for this kind of disease.

#### **CASE PRESENTATION**

#### Chief complaints

All patients reported to our department with chief complaints of pus discharge in their maxillary incisor regions.

#### History of present illness

All patients found pus discharge in their maxillary incisor regions 1-4 wk ago.

#### History of past illness

There was no history of trauma, and all the patients were systemically healthy.

#### Personal and family history

The personal and family history was noncontributory.

#### Physical examination

Patient information, such as age, sex, probing depth, etc. were accurately recorded in Table 1.

#### Laboratory examinations

Tooth extraction and sample collection: Intentional replantation was applied to treat these cases after root canal treatment. The tooth and the operating field were carefully decontaminated and disinfected with 1% povidone-iodine followed by 0.1% chlorhexidine solution. After the tooth was minimally invasively extracted from the alveolar bone, the palatal groove was observed directly (Figure 1A and 1B). We trisected the palatal groove region into three equal segments namely the apical 1/3 (GJ), medium 1/3 (GZ), and cervical 1/3 (GG). Twelve bacteria samples were collected from the three regions of the 4 teeth under strict aseptic conditions. Briefly, the root surface was gently washed with sterile saline to remove possible contamination during extraction, then sterile microsurgery curettes were used to scrape debris from the surface of the groove. The obtained debris was then transferred into cryotubes containing TE buffer (10 mmol/L Tris-HCl, 0.1 mmol/L EDTA, pH 7.6) and immediately frozen at -20 °C before further extraction and sequencing procedures.

DNA extraction and sequencing: Genomic DNA of the collected samples was extracted with the Power Soil DNA Kit (MoBio Laboratories, Carlsbad, CA, United States) according to the manufacturer's instructions. Concentration of the generated DNA was examined by a NanoDrop ND-1000 spectrophotometer (Thermo Scientific, United States). For high-throughput sequencing, the V4 variable regions of the 16S rRNA gene were amplified using primers[13] according to the Illumina 16S Metagenomic Sequencing Library Preparation instructions. The Illumina MiSeq was performed by Personalbio Biomedical Technology Co. Ltd. (Shanghai, China) as described elsewhere[14].

Scanning electron microscope examination: The teeth apexes were then cut during the intentional replantation procedure, immersed into 2.5% glutaraldehyde solution, and stored overnight at 4 °C, followed by gradient dehydration using alcohol at consecutive concentrations of 30%, 50%, 80%, 85%, 90%, 95%, and 100%. Then, the samples were rinsed in phosphate-buffer solution twice, followed by dehydration in a critical point device (Denton Vacuum DCP-1; Denton Vacuum, Moorestown, NJ) and gold sputter coating (Denton Vacuum Desk II; Denton Vacuum). The surface of the root tip was then examined under a scanning electron microscope (SEM) operated at 15 kV (Jeol JSM-5600 LV, Akishima, Tokyo, Japan).

#### Imaging examinations

Three-dimensional reconstruction for each case was conducted after cone-beam computed tomographic scanning using Mimics 17.0 software (Materialise Company, Belgium) using a 0.13 mm interval thickness with voxel sizes of 60 mm  $\times$  60 mm  $\times$  60 mm as described elsewhere[3].



Table 1 Demographic and clinical information of the participants								
Patient ID	Age in yr	Sex	Tooth number <sup>1</sup>	Groove type	Location ofthe groove	Probing depth of the localized periodontal pocket in mm	Groove's stop, examined during intentional replantation	
1	28	Male	7	п	Mesial	8	Junction of the medium and apical thirds of the root	
2	33	Male	7	Ι	Distal	10	Junction of the medium and apical thirds of the root	
3	36	Male	7	п	Distal	12	Root apex	
4	44	Female	7	Ι	Distal	12	Approaching the root apex (about 3 mm above the apex)	

<sup>1</sup>Applied with the universal numbering system.

#### Three-dimensional reconstruction and tooth apex morphology

Three-dimensional reconstruction of the infected teeth based on cone-beam computed tomographic scanning revealed that the 4 cases enrolled in this study could be classified into either type I or type II. Both type I (Figure 1C) and type II (Figure 1D) had a palatal groove that started from the cingulum and extended to the apex along the root surface, which was in agreement with the intraoperative awareness during intentional replantation (Figure 1A and 1B), but the groove depth of type II (Figure 1E) was deeper than that of type I (Figure 1F), and the type II groove extruded into the root canal to form a "C" shape. Simultaneously, the shape of the pulp cavity (Figure 1G and 1H) and its relationship with teeth (Figure 1I and 1J) were correspondingly changed.

SEM results suggested that there were highly polymicrobial communities dwelling in the apexes of the infected teeth. Analyses of the SEM photo captures revealed a rugged radicular surface and bacterial biofilms that mainly consisted of kinds of long bacillus, short bacillus, and coccus surrounded and covered the apical foramen and the external radicular surface (Figure 1K-M).

#### Sequencing results

A total of 1162 operational taxonomic units (OTUs) were obtained via the MiSeq, and these OTUs could be taxonomically assigned into 24 bacterial phyla, 51 classes, 91 orders, 185 families, and 339 genera. The numbers of OTUs and subsequently assigned taxa were not statistically different in the three parts of the root (P > 0.05) (Table 2). Of the OTUs, 67% were ubiquitously distributed in the full length of the palatal groove. There were 38 OTUs that could only be located on the apical portion of the root, followed by 33 OTUs exclusive to the cervical segment, and only 4 OTUs uniquely distributed in the middle third of the root.

#### Microbiota taxonomical composition

Regarding the phyla division, Firmicutes (average 40.7% ± 15.2%) and Proteobacteria (average 32.2% ± 9.0%) predominated in most of the samples, followed by Bacteroidetes (average 12.2%  $\pm$  8.8%) and *Fusobacteria* (average 5.6  $\pm$  10.8%), while there were also some exceptions that one of the middle 1/3 samples (GZ1) was predominated by Fusobacteria and Proteobacteria, and one of the cervical samples (GG1) harbored mostly the Bacteroidetes and Fusobacteria (Figure 2A). Viewing spatially, cervical portion of the roots harbored 40% of the Proteobacteria detected, much more than the other two parts (Figure 2B). However, Firmicutes was more frequently detected in the middle third samples (GZ). Some phyla including Synergistetes, Spirochaetes and TM7, though less abundant, were mostly exhibited at the apical end (Figure 2B).

Among the identified 339 genera, an unknown genus from the Bacillaceae family (15.2%), genera of Lactococcus (9.5%), Porphyromonas (8.7%), Rhodanobacter (6.4%), and Sediminibacterium (6.2%) were the only five genera that exhibited an abundance above 5%. Lactococcus was the most abundant genus in the apical samples (GJ, average  $12.4 \pm$ 3.6%), while the genus from the Bacillaceae family was the most abundant in both middle (GZ) and cervical (GG) samples (average 22.8 ± 22.7% and 11.2 ± 12.4%, respectively) (Figure 2C and 2D). Three genera, namely Peptococcus, Acholeplasma, and Brooklawnia, were found exclusively in the apical samples (GJ) with an incredibly low abundance (< 0.1%). Some genera that are frequently associated with endodontic infections were found below the top 30 abundance: Prevotella ranked number 30



Table 2 Taxonomic and spatial distribution of the identified operational taxonomic unit							
Sample ID	Phylum	Class	Order	Family	Genus	Species	
GJ1	686 <sup>1</sup>	686	679	598	391	92	
GZ1	513	513	501	452	327	75	
GG1	477	477	465	422	308	56	
GJ2	622	622	610	531	362	84	
GZ2	543	543	534	460	313	74	
GG2	583	583	567	500	340	75	
GJ3	573	573	560	479	287	70	
GZ3	428	428	419	374	244	52	
GG3	635	635	620	548	348	79	
GJ4	480	480	469	420	281	60	
GZ4	444	444	434	377	240	48	
GG4	402	402	391	367	258	41	

<sup>1</sup>Data represents numbers of operational taxonomic units identified in this sample categorized into this taxonomic level. GG: Cervical samples; GJ: Apical samples; GZ: Medium samples.

(0.7%), *Sphingomonas* ranked number 31 (0.6%), *Actinomyces* ranked number 32 (0.5%), *Tannerella* ranked number 42 (0.3%), *Acinetobacter* ranked number 43 (0.3%), *Capnocytophaga* ranked number 57 (0.1%), and *Enterococcus* ranked number 181 (below 0.1%).

#### **Richness and diversity**

All 690 taxa (final taxon to genus level) were used to perform alpha diversity analyses. Chao1 and angiotensin converting enzyme richness estimates were not significantly different (P > 0.05) among the three segments (Figure 3A and 3B). Likewise, comparison of the Shannon and Simpson indexes indicated that there were no significant differences (P > 0.05) in bacterial community diversity in the cervical, middle, and apical parts of the palatal groove (Figure 3C and 3D).

#### Bacterial community structure

Bacterial community structures in the collected samples were compared using UniFrac based on the phylogenetic relationships of representative reads from different samples, and the weighted UniFrac distances were utilized to conduct a principal coordinate analysis. The results suggested that samples originating from the same root had similar UniFrac distance ( $0.176 \pm 0.110$ ) to the average distance calculated from all samples (0.227  $\pm$  0.090; *P* > 0.05), meaning that microbial communities distributed in a ubiquitous pattern in all the tested samples regardless of whether the samples were collected from the same tooth or not. However, the data contained a few strong outliers (samples GG4, GG1, and GZ1), which exhibited significantly longer distances to the other samples. Visualization of the UniFrac analysis on phylogenetic distances amongst the different samples showed that patients 2 and 3 tooth samples clustered together, while the apical part of patient 1 (GI1) and the cervical portion of patient 4 (GG4) were way too far from their counterparts derived from the same root (Figure 4A). Similar results could also be obtained from the gradient heatmap describing abundances of the top 50 abundant genera in different samples (Figure 4B). Samples GJ2, GG2, GJ1, and GZ2 were clustered together as their microbial communities were all rich in genera such as *Streptococcus*, *Anoxybacillus*, *Sphingomonas*, and Lactococcus. Adjacent to the aforementioned four samples, GJ3, GG3, GZ3, GJ4, and GZ4 also grouped together, exhibiting higher contents of Rhodanobacter and Burkholderia. On the other hand, the three outliners, GG4, GZ1, and GG1, were found to be dominated by periodontal infection-related genera including Porphyromonas, Tannerella, Fusobacterium, Treponema, and Prevotella.

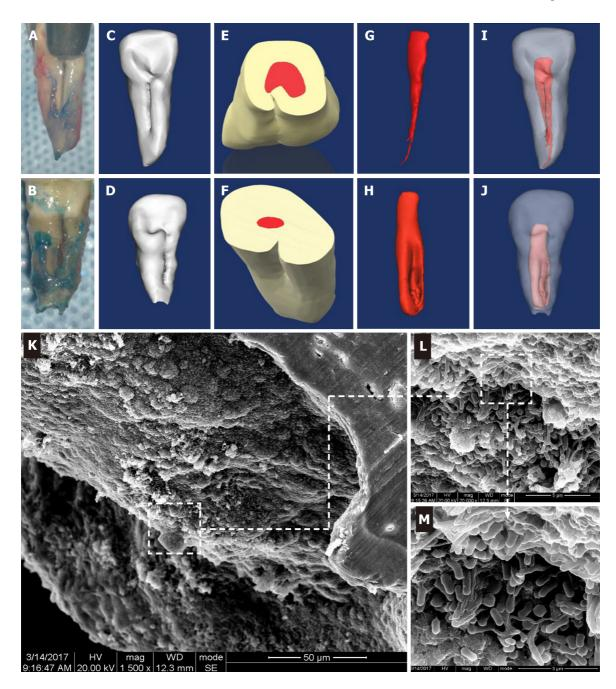

Figure 1 Three-dimensional reconstruction of the teeth with palatal radicular groove and representative scanning electron microscope images for resected root apex. A and B: Intraoperative awareness of palatal groove during intentional replantation; C and D: Lingual view of the threedimensional reconstruction models of type I and type II palatal grooves; E-J: Shapes of the pulp cavity associated with type I and II palatal grooves and their spatial and configurational relationship with the root; K-M: Gradually magnified scanning electron microscope photograph series of the biofilm covering the root apex of tooth with palatal radicular groove associated infection (K: × 1500; L: × 2000; M: × 4000).

#### **FINAL DIAGNOSIS**

Four patients were diagnosed with palatal radicular grooves in permanent maxillary lateral incisors.

#### TREATMENT

Four patients were treated with nonsurgical root canal therapy in combination with intentional replantation in the Department of Conservative Dentistry and Endodontics of the West China Hospital of Stomatology at Sichuan University.

Gaisbideng® WJCC | https://www.wjgnet.com

#### Tan XL et al. Microbiota in palatal radicular groove

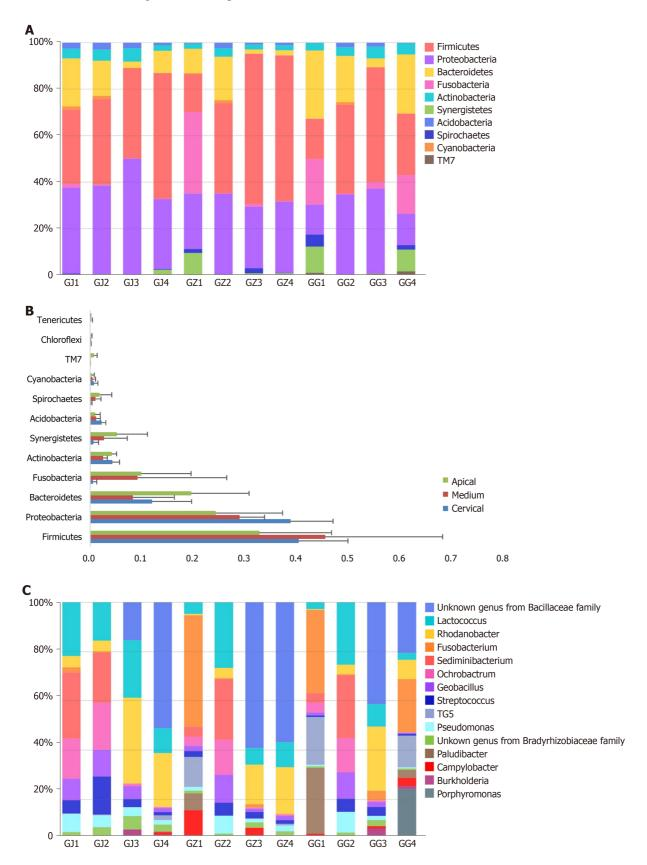

Saisbideng® WJCC https://www.wjgnet.com

August 16, 2021 Volume 9 Issue 23

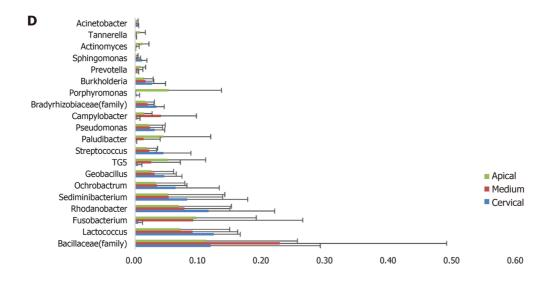

**Figure 2 Distribution and abundance of phyla and genera.** A and B: Distribution and abundance of phyla (relative abundances > 0.2%) in the microbiota derived from various sections of palatal grooves accompanied with endodontic-periodontal diseases; C and D: Distribution and abundance of genera (relative abundances > 1.5%) in the microbiota derived from various sections of palatal grooves accompanied with endodontic-periodontal diseases. GG: Cervical samples; GJ: Apical samples; GZ: Middle samples.

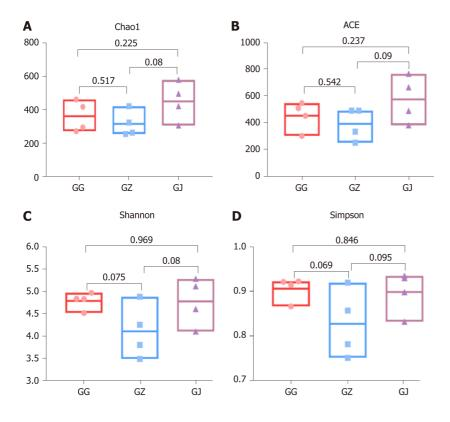

Figure 3 Alpha diversity analyses of bacterial communities in various sections of palatal grooves diagnosed with endodontic-periodontal infections. A: The Chao1 richness estimator; B: The angiotensin converting enzyme richness estimator; C: The Shannon diversity index; D: The Simpson diversity index. Boxes and dots represent the values generated from each group. Line in the middle of the column indicates the average value of each part. *P* values were shown above the connection lines, and no significant differences were detected among groups. ACE: Angiotensin converting enzyme; GG: Cervical samples; GJ: Apical samples; GZ: Middle samples.

#### OUTCOME AND FOLLOW-UP

All patients could achieve a soundness prognosis at 1 year follow-up with excellent periradicular healing.

Raishideng® WJCC | https://www.wjgnet.com

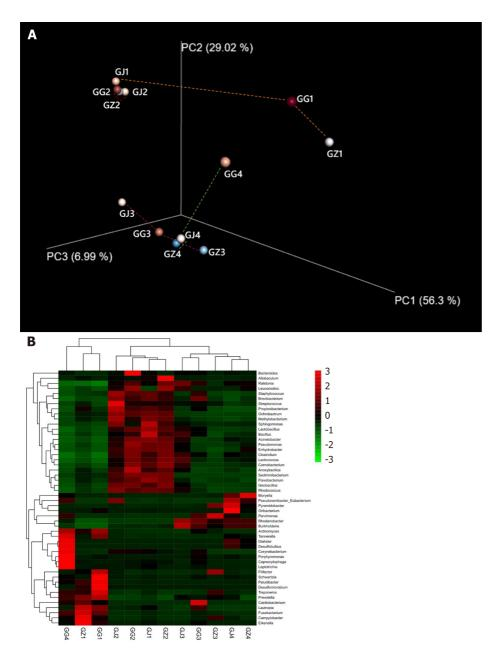

Figure 4 Bacterial community structures. A: Principal coordinates analysis plot of the phylogenetic distances (Weighted UniFrac) among the segments from 4 infected roots with palatal grooves. Principal coordinates PC1, PC2, and PC3 explained 56.30%, 29.02%, and 6.99% of the overall variance among the samples, respectively. Segments (GJ, GZ, and GG) from the same root (labeled with the same number) are connected with dashed lines. Segment groups differ in their phylogenetic relatedness from being very adjacent or similar (root 2 and 3) to very distant or phylogenetically different (GJ1 and GG4 from root 1 and 4, respectively); B: Cluster and comparison of the samples at the genus level using a gradient heat map (microbiota with the top 50 abundance). GJ: Apical samples; GZ: Middle samples; GG: Cervical samples.

#### DISCUSSION

In this study for the first time, we reported the microbial composition and structure inside the niches of palatal grooves. Our results suggested that the ecological niches inside the palatal grooves harbored a distinct and highly polymicrobial community. Palatal radicular grooves are always found to be involved in periodontal-endodontic deformity. Like several other human endogenous infections including endodontic infections and periodontitis[15-17], palatal grooves accommodating a set of highly organized bacterial communities can serve as a favorable channel for the invasion and progression of periodontal-endodontic lesions. But unfortunately, traditional therapeutic measures such as root canal treatment and periodontal management lack effectiveness in treating this kind of disease.

Recently, cases were reported to handle this condition with innovative strategies including root canal treatment followed by intentional replantation[3,18] and enamel



Zaishideng® WJCC | https://www.wjgnet.com

matrix augmented periodontal regeneration[19], but the long-term follow-ups are necessary to illustrate the effectiveness of these cases. In this case report, under the intentional replantation procedure, the clinician could clean a vast amount of bacterial plaque, granulation tissues, and caries that were often noted on the surface of the grooves. Thus, intentional replantation is likely to be a sufficient treatment for clearing the apical- and periodontal-infected tissues. However, a long-time follow-up is still needed concerning the possible complications such as alternative absorption under intentional replantation. In this context, the exploration and identification of community profiles involved in palatal radicular grooves may represent an important step towards a better understanding of the pathogenesis of the disease as well as the establishment of more effective therapeutic protocols[20].

With the aid of high-throughput sequencing techniques, researchers are able to characterize the apical periodontitis associated microbiota in a more accurate and effective way, and majority of the results suggested that the most frequently detected bacterial populations during apical inflammations were classified within the phyla of Firmicutes, Bacteroidetes, Proteobacteria, Actinobacteria, and Fusobacteria, where Proteobacteria, Firmicutes, and Bacteroidetes were always prevalent[12,21]. Our results partially concurred with this consensus that Firmicutes and Proteobacteria were the most abundant phyla detected, followed by Bacteroidetes and Fusobacteria. The total abundances of these four phyla accounted for 89% of the phyla detected, while Actinobacteria was merely 3.6%. This consistency indicated that the microbial community within the palatal grooves shared some common features with those of the periradicular lesions, and partially explained why palatal groove related deformity could cause pulp infection and necrosis.

Intriguingly, in a study conducted by Vengerfeldt et al[20] Proteobacteria was the most abundant phyla in the root sample of an apical abscess patient, and the high proportion of Proteobacteria detected in our case might be part of the reason why all the patients enrolled in this experiment suffered from pus discharge in their maxillary incisor regions. Fusobacterium, which occupied 93% of the bacterial population within the phylum of Fusobacteria detected in our current research, has regularly been associated with periodontal disease and has also been related to polymicrobial infections due to bacterial synergism[17,22]. More specifically, high abundance of Fusobacterium was detected in the cervical portion of patient 1 and 4 and the middle portion of patient 1, while Porphyromonas, another periodontal pathogenic genus and the third abundant genus detected in all the samples, was also enriched in the cervical part of patient 4. The relatively high dominance of genera related to periodontal infection in the region of palatal groove might indicate its microbiological resemblance with the subgingival niches, implying the community shift between these niches, and the potential related polymicrobial synergy might also add difficulties to the control and treatment of the palatal groove deformity associated periodontal-endodontic infections.

The top two most abundant genera were unknown members of the Bacillaceae family and the genus Lactococcus. Bacillus pumilus from the Bacillaceae family has been isolated from endodontic and periodontal lesions, which shows elastin and collagen dissolution activities, and is deemed as a potential virulence pathogen contributing to apical and periodontal tissue damage during inflammation[23]. Another well-known Bacillus species Bacillus subtilis is widely used as the standard strain in the construction of endodontic infection models[24,25]. Lactcoccus lactis has been isolated from endodontic biofilms associated with apical periodontitis and cellulitis and exhibited multidrug resistance<sup>[26]</sup>. This evidence implies that members isolated from the family of Bacillaceae and the genus of Lactococcus in this case might possess some endodontic and periodontal pathogenic potential as well and are worthy of further investigation.

While most of the genera obtained via MiSeq were endodontic associated bacteria, most of these taxa were at low abundances. Taxa from the genera Rhodanobacter and Sediminibacterium, however, turned out to be the third and fifth most abundant genus in our analysis, respectively. Rhodanobacter and Sediminibacterium have always been isolated from the soil and sediment microbiota [27,28], and we were the first to detect these two genera in endodontic-periodontal infection. Considering the relatively high dominance of these genera in our samples, it is urgent to elaborate the involvements and pathogenesis of *Rhodanobacter* and *Sediminibacterium* in endodontic inflammations. Some genera frequently associated with endodontic infections, such as *Enterococcus*[6], was found in low abundance (0.02%) in the full length of the palatal grooves, which may suggest that the apical bacteria composition has changed in the palatal radicular groove context and indicated potential apical-cervical communication and substance shift by means of the palatal grooves.

It is well known that the more apical the root is, the more complex the networks of canals are, and this phenomenon would result in a sharp decrease of fresh nutrients and oxygen in the apical area of root canals compared to their coronal counterparts [8, 12], and thus more obligate anaerobes and fastidious bacteria can be detected in the apical region<sup>[29]</sup>. However, though SEM examination revealed highly complex biofilms forming on the apical end of the root, we have not found significant differences of bacterial distribution among the apical, middle, and cervical samples in our current research. This might be attributable to the limit of our sample capacity. Meanwhile, another possible explanation could be that the existence of palatal groove serves as a bypath for the apex and periodontal tissue, and this in turn reduces the nutrition and oxygen gradient between the apical and cervical segments, which end up with a similar distribution of microbial communities through the palatal grooves.

#### CONCLUSION

Within the limitation of this study, we demonstrated some features of the microbiota in palatal radicular groove with concomitant periodontal-endodontic deformity. The unique ecological niches inside the palatal grooves harbored bacterial communities that shared the composition of both the endodontic and periodontal infection related microbiota and indicated the potential communication between the apical and cervical parts of the groove, which may impair the outcome of traditional therapeutic methods such as root canal treatment and periodontal management. Some taxa such as Firmicutes, Proteobacteria, Fusobacterium, and Rhodanobacter were highlighted for their relatively high abundance, and their accurate functions in the initiation and progression of palatal groove associated endodontic-periodontal infections still needs further exploration.

#### REFERENCES

- Lara VS, Consolaro A, Bruce RS. Macroscopic and microscopic analysis of the palato-gingival groove. J Endod 2000; 26: 345-350 [PMID: 11199752 DOI: 10.1097/00004770-200006000-00009]
- Cho YD, Lee JE, Chung Y, Lee WC, Seol YJ, Lee YM, Rhyu IC, Ku Y. Collaborative Management of Combined Periodontal-endodontic Lesions with a Palatogingival Groove: A Case Series. J Endod 2017; 43: 332-337 [PMID: 27989583 DOI: 10.1016/j.joen.2016.10.003]
- Tan X, Zhang L, Zhou W, Li Y, Ning J, Chen X, Song D, Zhou X, Huang D. Palatal Radicular 3 Groove Morphology of the Maxillary Incisors: A Case Series Report. J Endod 2017; 43: 827-833 [PMID: 28343927 DOI: 10.1016/j.joen.2016.12.025]
- 4 Castelo-Baz P, Ramos-Barbosa I, Martín-Biedma B, Dablanca-Blanco AB, Varela-Patiño P, Blanco-Carrión J. Combined Endodontic-Periodontal Treatment of a Palatogingival Groove. J Endod 2015; 41: 1918-1922 [PMID: 26395912 DOI: 10.1016/j.joen.2015.08.008]
- 5 Marsh PD, Zaura E. Dental biofilm: ecological interactions in health and disease. J Clin Periodontol 2017; 44 Suppl 18: S12-S22 [PMID: 28266111 DOI: 10.1111/jcpe.12679]
- 6 Ozok AR, Persoon IF, Huse SM, Keijser BJ, Wesselink PR, Crielaard W, Zaura E. Ecology of the microbiome of the infected root canal system: a comparison between apical and coronal root segments. Int Endod J 2012; 45: 530-541 [PMID: 22251411 DOI: 10.1111/j.1365-2591.2011.02006.x]
- Takahama A, Rocas IN, Faustino ISP, Alves FRF, Azevedo RS, Gomes CC, Araujo-Filho WR, 7 Siqueira JF. Association between bacteria occurring in the apical canal system and expression of bone-resorbing mediators and matrix metalloproteinases in apical periodontitis. Int Endod J 2018; 51: 738-746 [DOI: 10.1111/iej.12895]
- Pham LC, van Spanning RJ, Röling WF, Prosperi AC, Terefework Z, Ten Cate JM, Crielaard W, 8 Zaura E. Effects of probiotic Lactobacillus salivarius W24 on the compositional stability of oral microbial communities. Arch Oral Biol 2009; 54: 132-137 [PMID: 18976742 DOI: 10.1016/j.archoralbio.2008.09.007]
- Sánchez-Sanhueza G, Bello-Toledo H, González-Rocha G, Gonçalves AT, Valenzuela V, Gallardo-Escárate C. Metagenomic study of bacterial microbiota in persistent endodontic infections using Nextgeneration sequencing. Int Endod J 2018; 51: 1336-1348 [PMID: 29786880 DOI: 10.1111/iej.12953]
- 10 Simon JH, Dogan H, Ceresa LM, Silver GK. The radicular groove: its potential clinical significance. J Endod 2000; 26: 295-298 [PMID: 11199740 DOI: 10.1097/00004770-200005000-00012]
- Kishan KV, Hegde V, Ponnappa KC, Girish TN, Ponappa MC. Management of palato radicular 11 groove in a maxillary lateral incisor. J Nat Sci Biol Med 2014; 5: 178-181 [PMID: 24678222 DOI: 10.4103/0976-9668.127322
- 12 Manoil D, Al-Manei K, Belibasakis GN. A Systematic Review of the Root Canal Microbiota Associated with Apical Periodontitis: Lessons from Next-Generation Sequencing. Proteomics Clin



Appl 2020; e1900060 [DOI: 10.1002/prca.201900060]

- Chen H, Hu HY, Chen QQ, Shi ML, Jin RC. Successful start-up of the anammox process: Influence 13 of the seeding strategy on performance and granule properties. Bioresour Technol 2016; 211: 594-602 [PMID: 27043054 DOI: 10.1016/j.biortech.2016.03.139]
- 14 Ji L, Zhang Q, Fu X, Zheng L, Dong J, Wang J, Guo S. Feedback of airborne bacterial consortia to haze pollution with different PM2.5 levels in typical mountainous terrain of Jinan, China. Sci Total Environ 2019; 695: 133912 [PMID: 31425993 DOI: 10.1016/j.scitotenv.2019.133912]
- 15 Montagner F, Jacinto RC, Signoretti FG, Sanches PF, Gomes BP. Clustering behavior in microbial communities from acute endodontic infections. J Endod 2012; 38: 158-162 [PMID: 22244629 DOI: 10.1016/j.joen.2011.09.029]
- 16 Gomes BP, Berber VB, Kokaras AS, Chen T, Paster BJ. Microbiomes of Endodontic-Periodontal Lesions before and after Chemomechanical Preparation. J Endod 2015; 41: 1975-1984 [PMID: 26521147 DOI: 10.1016/j.joen.2015.08.022]
- 17 Mombelli A. Microbial colonization of the periodontal pocket and its significance for periodontal therapy. Periodontol 2000 2018; 76: 85-96 [PMID: 29193304 DOI: 10.1111/prd.12147]
- 18 Yan H, Xu N, Wang H, Yu Q. Intentional Replantation with a 2-segment Restoration Method to Treat Severe Palatogingival Grooves in the Maxillary Lateral Incisor: A Report of 3 Cases. J Endod 2019; 45: 1543-1549 [PMID: 31676043 DOI: 10.1016/j.joen.2019.09.007]
- 19 Corbella S, Alberti A, Zotti B, Francetti L. Periodontal Regenerative Treatment of Intrabony Defects Associated with Palatal Grooves: A Report of Two Cases. Case Rep Dent 2019; 2019: 8093192 [PMID: 31281682 DOI: 10.1155/2019/8093192]
- Vengerfeldt V, Špilka K, Saag M, Preem JK, Oopkaup K, Truu J, Mändar R. Highly diverse 20 microbiota in dental root canals in cases of apical periodontitis (data of illumina sequencing). J Endod 2014; 40: 1778-1783 [PMID: 25227214 DOI: 10.1016/j.joen.2014.06.017]
- Qian W, Ma T, Ye M, Li Z, Liu Y, Hao P. Microbiota in the apical root canal system of tooth with 21 apical periodontitis. BMC Genomics 2019; 20: 189 [PMID: 30967114 DOI: 10.1186/s12864-019-5474-v
- Yun KH, Lee HS, Nam OH, Moon CY, Lee JH, Choi SC. Analysis of bacterial community profiles 22 of endodontically infected primary teeth using pyrosequencing. Int J Paediatr Dent 2017; 27: 56-65 [PMID: 26872127 DOI: 10.1111/ipd.12226]
- Johnson BT, Shaw LN, Nelson DC, Mayo JA. Extracellular proteolytic activities expressed by 23 Bacillus pumilus isolated from endodontic and periodontal lesions. J Med Microbiol 2008; 57: 643-651 [PMID: 18436599 DOI: 10.1099/jmm.0.47754-0]
- 24 Böhm AL, Koch M, Rosiwal S, Burkovski A, Karl M, Grobecker-Karl T. Electrochemical Disinfection of Experimentally Infected Teeth by Boron-Doped Diamond Electrode Treatment. J Clin Med 2019; 8 [PMID: 31766433 DOI: 10.3390/jcm8122037]
- Subha N, Prabhakar V, Koshy M, Abinaya K, Prabu M, Thangavelu L. Efficacy of peracetic acid in 25 rapid disinfection of Resilon and gutta-percha cones compared with sodium hypochlorite, chlorhexidine, and povidone-iodine. J Endod 2013; 39: 1261-1264 [PMID: 24041388 DOI: 10.1016/j.joen.2013.06.022]
- Kaboré WAD, Dembélé R, Bagré TS, Konaté A, Boisramé S, Chevalier V, Konsem T, Traoré AS, 26 Barro N. Characterization and Antimicrobial Susceptibility of Lactococcus lactis Isolated from Endodontic Infections in Ouagadougou, Burkina Faso. Dent J (Basel) 2018; 6 [PMID: 30544668 DOI: 10.3390/dj6040069]
- Dahal RH, Chaudhary DK, Kim J. Rhodanobacter hydrolyticus sp. nov., a novel DNA- and tyrosine-27 hydrolysing gammaproteobacterium isolated from forest soil. Int J Syst Evol Microbiol 2018; 68: 2580-2586 [PMID: 29952746 DOI: 10.1099/ijsem.0.002881]
- 28 Song Y, Jia J, Liu D, Choi L, Wang G, Li M. Sediminibacterium roseum sp. nov., isolated from sewage sediment. Int J Syst Evol Microbiol 2017; 67: 4674-4679 [PMID: 28984225 DOI: 10.1099/ijsem.0.002355]
- Kreft JU. Biofilms promote altruism. Microbiology (Reading) 2004; 150: 2751-2760 [PMID: 29 15289571 DOI: 10.1099/mic.0.26829-0]





### Published by Baishideng Publishing Group Inc 7041 Koll Center Parkway, Suite 160, Pleasanton, CA 94566, USA Telephone: +1-925-3991568 E-mail: bpgoffice@wjgnet.com Help Desk: https://www.f6publishing.com/helpdesk https://www.wjgnet.com

